

CASE REPORT

Surgical Management of Granular Cell Tumor of the Orbit: Case Report and Literature Review

Jahan Abtahi^{1,*}, Iman Malakuti¹ and Aida Ajan¹

¹Department of Oral and Maxillofacial Surgery, Linköping University Hospital, SE-581 85 Linköping, Sweden

Abstract:

Introduction:

Granular Cell Tumors (GCTs) of the orbit are rare-entity soft-tissue tumors, and few reports have been published in the literature. The treatment of the choice is total excision. Early diagnosis prior to surgery is valuable for the distinction of malignant from benign tumor.

Case presentation:

We report a case of a 55-year-old woman with a solitary slow-growing mass in the right orbit with the involvement of the rectus inferior muscle, and present a review of the recent literature. The lesion had a diameter of 1 cm and was noticed 2 years before the examination. Excisional biopsy confirmed the diagnosis of GCT. The tumor was resected through a retroseptal transconjunctival approach. The final histological examination revealed findings characteristic of GCT, including positive reaction for protein S-100, SOX10, and calcitonin and negative reaction for desmin, myogenin, Smooth Muscle Antigen (SMA), Melan-A, and HMB-45. There were no signs of malignancy in this sample. Disturbance of motility was not noted by the patient after surgery.

Conclusion:

GCT should be included in the differential diagnosis of intraorbital lesions, particularly those that involve the orbit muscles. A biopsy is recommended before surgical resection, to exclude malignancy and prevent radical resection.

Keywords: Granular cell tumor, Orbit, Protein S-100, Inferior rectus muscle, Magnetic resonance imaging, Biopsy.

Article History	Received: December 7, 2018	Revised: December 14, 2018	Accepted: December 27, 2018

1. INTRODUCTION

Granular Cell Tumor (GCT) is mostly a benign soft-tissue tumor with a Schwann cell phenotype that can arise in any site in the body [1]. The most common sites are arm, chest wall, and tongue [2]. GCT was described by Abrikossoff in 1926 as a tumor of the tongue with granular cells derived from striated muscle [3]. This tumor was initially called granular cell myoblastoma or myoblastic myoma due to the location. However, this terminology is now considered to be controversial due to the histogenesis of the tumor [3].

The occurrence of GCT in the orbit is very rare, and to date, only a few cases have been reported in the literature in English. GCT of the orbit presents as a slow-growing, solitary, well-demarcated unilateral lesion. Common clinical manifestations are swelling and pain, alone or in combination [1]. The condition is most common in women between the fourth and the sixth decades of life [4]. The presenting symptoms are diplopia, proptosis, and ocular dysmotility [4].

GCT should be considered in the differential diagnosis of orbital mass, especially when the extraocular muscles are affected [1, 4, 5]. Involvement of ocular muscles and proptosis has been reported in 84.6% of orbital GCT cases [6]. Several imaging modalities have been used in patients with GCT of the orbit, including Computed Tomography scan(CT-scan) and Magnetic Resonance Imaging (MRI) [7, 8]. Radiological examinations reveal information such as tumor size, extent of the tumor, and metastatic spread [9]. Positron Emission Tomography and Magnetic Resonance Imaging (PET/ MRI) are more accurate than CT for the description of tumor involvement and soft tissue invasion [10]. However, microscopic analysis of the tumor is regarded as the gold standard for distinguishing between malignant tumor and benign tumor [11]. Although GCTs are mostly benign tumors, Malignant

^{*} Address correspondence to this author at the Department of Oral and Maxillofacial Surgery, Linköping University Hospital, SE-581 85 Linköping, Sweden; Tel: +46 101038551; Fax: +46 101038565; E-mail: Jahan.abtahi@regionostergotland.se

Granular Cell Tumors (MGCTs) comprise approximately 1-3% of all granular cell tumors [5]. This type has an aggressive growth with a high rate of recurrence [5]. The histological differentiation of MGCTs from benign GCTs is crucial for treatment outcome. The most characteristic histological criteria for MGCT are mitotic activity, necrosis, increase in nuclear/cytoplasmic ratio, and pleomorphism [12].

Although GCT is a neoplasm derived from neural crest cells, many pathologists routinely employ immunohistochemical nuclear staining, such as for S-100 and Sox-10, for diagnostic purposes [13, 14]. The treatment of choice for orbital GCT is surgical excision. However, following surgery, the risk of diplopia is high due to damage to extraocular muscles [4, 5].

Here we present a case of orbital GCT with the involvement of the rectus inferior muscle, along with a review of the recent literature. The importance of excisional biopsy and immunohistochemical analysis for correct diagnosis and treatment strategies are also discussed in this article.

2. CASE PRESENTATION

A 55-year-old woman was referred to the Department of Otorhinolaryngology, Head and Neck Surgery, Linköping University Hospital, Sweden, for evaluation of swelling at the lateral border of the right eye (Fig. 1a). No pain or visual disturbances were experienced by the patient. She had a 2-year history of swelling without any family history of malignancy or chronic disease. By palpation, a cartilaginous-like tumor with good motility and a smooth surface was felt at the conjunctive side of the right lower lid. Further investigation with slit-lamp biomicroscopy showed the presence of a subconjunctival mass adjacent to the right inferior rectus muscle. Force duction test did not reveal any restriction of muscle movement. Complete ophthalmological examination revealed intraocular pressure of 17 mm Hg on the right side and 15 mm Hg on the left side, with normal ocular motility. Visual acuity was 20/20 in both eyes. CT-scan showed a homogeneous soft-tissue mass of 14 × 14×8 mm in the right retrobulbar space, with bone erosion (Fig. 1b). Further MRI examination showed a solitary softtissue mass adjacent to the rectus inferior muscle (Figs. 1c & d). Excisional biopsy was performed, and histological examination identified the lesion as GCT (Fig. 2); H&E, magnification × 20). The histological pattern included lymphoid cells, fibrous stroma, and large polygonal eosinophilic cells with abundant granular cytoplasm and round nuclei. There were no signs of malignancy.

The tumor was resected through a transconjunctival approach using general anesthesia (Figs. **3a** & **3b**). The lower eyelid was everted using two stitches of 5-0 nylon through the tarsal plate. The incision was made using retroseptal approach through mucous membrane tissue in the right inferior fornix of the periorbital soft tissue (3 mm below the tarsus). The excised tumor measured 19 ×16 × 8 mm; it was firm and avascular (Figs. **3a** & **3b**). The tumor was infiltrated within the inferior rectus muscle, which made it difficult to excise completely.

Thus, we had to remove the tumor with approximately 1 mm of the right lateral border of the inferior rectus muscle. Finally, the conjunctiva was closed with two 4-0 resorbable sutures.

Macroscopic appearance of the tumor revealed a gray-tancolored to brownish mass measuring $19 \times 16 \times 8$ mm (Fig. 3c). The specimen was fixed in 10% buffered neutral formalin, routinely processed, and embedded in paraffin wax. Sections were stained with Hematoxylin and Eosin (H & E). Final microscopic examination revealed a homogeneous population of large, round tumor cells with small nuclei and abundant eosinophilic granular cytoplasm infiltrating dense fibroconnective tissue (H & E, magnification ×40) (Fig. 3d). There were no signs of cell atypia, necrosis, or increased mitotic activity at higher magnification (H&E, magnification ×40) (Fig. 3d). On immunohistochemical staining, the granular cells were immunereactive for the proteins S-100 (Fig. 3e), SOX10, and calcitonin and also negative for desmin, myogenin, Smooth Muscle Antigen (SMA), Melan-A, and HMB-45. Proliferation activity of tumor cells for Ki67 was 1-2%.

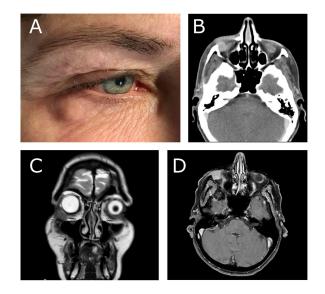

Fig. (1). A-D. Clinical photograph and radiological imaging of patient with granular cell tumor. A. Clinical photograph with swelling at the lateral border of the right eye. B. preoperative CT-scan. C and D. Preoperative MRI.

Postoperatively and until two months after surgery, the patient experienced diplopia in sight direction laterally downwards. The ophthalmological examination showed some reduction in elevation and lateral movement of the right eye. Six months later, MRI radiography revealed postoperative fibrosis with no signs of inferior rectus muscle entrapment (Figs. **4a** & **4b**). At 1.5-year follow-up, no diplopia was recorded. Ophthalmological examination revealed intraocular pressure of 15 mm Hg on the right side and 14 mm Hg on the left side, normal ocular motility, and visual acuity. In this case, no recurrence was noted at 1.5-year follow-up, either clinically or radiologically (Figs. **4c** & **4d**).

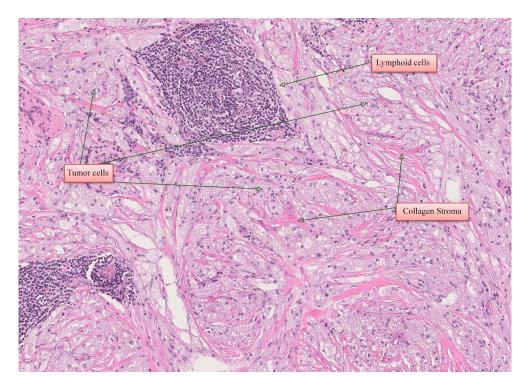

Fig. (2). Histological image of the excisional biopsy (H & E, magnification ×20).

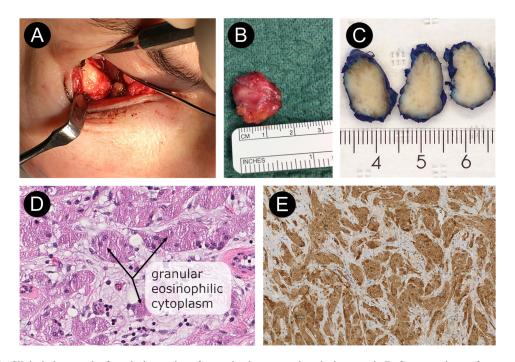

Fig. (3). A-E. A. Clinical photograph of surgical resection of tumor by the transconjunctival approach. B. Gross specimen of tumor mass. C. Gross sections of tumor mass. D. Histological photograph of GCT (H & E, magnification ×40). E. Immunohistochemical staining with antibodies that were immune-reactive to S100.

3. LITERATURE REVIEW

A PubMed search was performed up until April 2018 on the terms "Granular Cell Tumor" and "Orbit". Case reports written in English were included. Cases written in other languages and those with ocular adnexa involvement were

excluded.

Demographic data on age, gender, symptoms, duration of symptoms, ophthalmological findings and restriction in ocular movement were registered. We also analyzed treatment strategies and recurrence rate. The present paper is authored as a narrative review contribution.

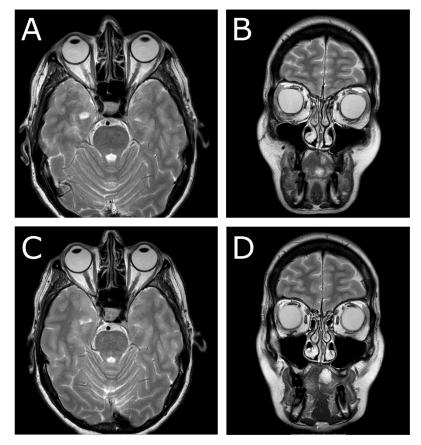

Fig. (4). A and B. MRI six months postoperatively. C and D. One-year follow-up with MRI.

3.1. Demographic Outcome and Clinical Manifestations

A PubMed search gave 35 articles in total. We excluded five articles (six cases) due to being written in German. Altogether, 30 articles (involving 38 cases, 15 males and 20 females with a mean age of 44.4 years (range 4-75 years) were included in the study. Demographic data are given in Table **1**.

Table 1. Demographics and clinical features of GCTs.

3.2. Treatment Strategies and Recurrence Rate

The different treatment strategies presented in previous studies included total resection, subtotal resection, biopsy and follow-up, and lastly additional treatment with radiotherapy and systemic chemotherapy. Recurrence rates for GCTs according to treatment, age, and site of origin are presented in Table **2**.

Authors and Years	No. of Cases	Age	Sex	Symptoms	Duration of Symptoms	Ophthalmological Findings	Restriction in Ocular Movement	Benign/Malignant
Abtahi <i>et al.</i> 2018*	1	55	F	Swelling	Not stated	Increased intraocular pressure	ular pressure No Benign	
Yang et al. 2017	1	54	М	Diplopia	Sudden onset	Ptosis	Lateral	Benign
Ullivieri et al.2017	1	36	F	Diplopia, proptosis	1 year	Ptosis	Not stated	Benign
Zhang et al. 2016	Zhang <i>et al.</i> 2016 3		F	Swelling	1 month	Ptosis, lateral deviation of the globe	Not stated	Benign
	68 1		F	Not stated	Not stated	Not stated	Not stated	Benign
		15	М	Headache, pain	Sudden onset	Not stated	Not stated	Benign
Yuan et al. 2016	1	37	F	Diplopia, photophobia	6 months	Ptosis, abnormal light reflex, All directions visual acuity affected		Benign
Morita et al. 2015	1	40	F	Not stated	Not stated	Not stated	Not stated	Malignant
Germano <i>et al.</i> 2015	1	49	F	Diplopia, proptosis, exophthalmos	2 months	Ptosis, partial occlusion of the lid, visual acuity affected	Not stated	Benign

(Table 1) contd.....

Authors and Years	No. of Cases	Age	Sex	Symptoms	Duration of Symptoms	Ophthalmological Findings	Restriction in Ocular Movement	Benign/Malignant
De La Vega <i>et al.</i> 2015	1	37	М	Diplopia, headache	2 months	Ptosis, lid retraction	Elevation and depression	Benign
Salour et al. 2013	1	50	F	Diplopia, displacement of the eye globe	4 years	Ptosis, visual acuity affected, afferent pupillary defect	Elevation and depression	Benign
Fernandes <i>et al.</i> 2012	1	53	F	Proptosis	Slow progression	Upward displacement of the eye globe	Not stated	Benign
Ribeiro <i>et al.</i> 2012	1	74	М	Diplopia, proptosis, ptosis	3 years	Ptosis, superior displacement of the eye globe	Elevation, abduction, adduction	Benign
Guerriero <i>et al.</i> 2011	1	65	F	Sudden blindness	4 years	Ptosis, no light perception, forward displacement of the eye globe	All directions	Benign
Poyraz et al. 2009	1	53	F	Diplopia, swelling	Long-standing	Superior displacement of the eye globe	Elevation	Benign
Golio et al. 2006	1	49	F	Proptosis, displacement of the eye globe	2 years	Visual acuity affected	Elevation	Benign
Ahdoot <i>et al.</i> 2005	1	56	F	Asymptomatic	Not stated	Choroidal striae	Elevation	Benign
Callejo <i>et al.</i> 20001	1	72	М	Diplopia, proptosis	Not stated	Ptosis, visual acuity affected	Abduction and adduction	Malignant
Allaire et al. 1995	1	35	F	Diplopia, swelling	2 months	Swelling of lower lid	Elevation and depression	Benign
Rodriguez <i>et al.</i> 1993	1	56	М	Diplopia	1 year	Limitation of downward vision, torticollis	Elevation and depression	Benign
McNab <i>et al</i> . 1991	4	4	F	Proptosis left divergent squint	3 months	Ptosis, visual acuity affected, reduced color perception	Elevation and adduction	Benign
		27	F	Ptosis	1 year	Ptosis	No	Benign
		54	М	Diplopia, displacement of the eye globe	10 months	Hypertropia	Depression	Benign
		37	М	Diplopia	8 months	Ptosis, visual acuity affected, lateral displacement of the eye globe	Abduction	Benign
Moseley <i>et al.</i> 1991	4	36	М	Diplopia, pain	1 year	Ptosis, afferent pupillary defect and edema	No	Benign
		51	М	Diplopia, swelling	l year	Palpable mass in lower lid, superior displacement of the eye globe	Not stated	Benign
		29	F	Ptosis, lid lag	1 year	Not stated	Not stated	Benign
		4	F	Proptosis, left divergent squint	Rapid progression	Visual acuity affected	Not stated	Benign
Jaeger et al. 1987	1	71	F	Swelling	1 month	Not stated	Not stated	Benign
Dolman <i>et al.</i> 1987	1	44	М	Diplopia	11 months	Visual acuity affected, superior displacement of the eye globe	Elevation, abduction	Benign
Ueda et al. 1986	1	18	F	Diplopia, pain, exophthalmos	2 years	Ptosis, visual acuity affected Not state		Benign
Singleton <i>et al.</i> 1983	1	42	F	Diplopia, displacement of the eye globe	2 years	Not stated Not stated		Benign
Karcioglu <i>et al.</i> 1983	1	65	F	Proptosis, visual acuity affected	2 years	Visual acuity affected, superior displacement of the eye globe	Downward and inferior	Benign
Goldstein BG et al. 1982	1	51	F	Diplopia	1 months	Visual acuity affected, superior displacement of the eye globe	Downward	Benign
Drummond <i>et al.</i> 1979	1	43	F	Proptosis, visual acuity affected	3 months	Visual acuity affected, anterior displacement of the eye globe	No	Benign
Müller et al. 1978	1	75	М	Left-sided deafness, loss of sight	6 years	Left-sided blindness, atrophy of optic nerve	Not stated	Malignant

38 The Open Dentistry Journal, 2019, Volume 13

(Table 1) contd	
-----------------	--

Authors and Years	No. of Cases	Age	Sex	Symptoms	Duration of Symptoms	Ophthalmological Findings	Restriction in Ocular Movement	Benign/Malignant
Gonzalez <i>et al.</i> 1975	1	8	М	Epiphora, conjunctival hyperemia, pain	7 months	Visual acuity affected	Not stated	Benign
Shang-Hsien <i>et al.</i> 1955	1	23	М	Diplopia, proptosis, headache	2 months	Visual acuity affected, upper lid dropped	Downward, outward	Benign
Dunnington <i>et al.</i> 1948	2	36	F	Proptosis, Drooping of the lid	19 months	Ptosis	Upward	Malignant
		40	М	Redness and swelling of the lid	Not stated	Upward and lateral displacement of the eye globe	Not stated	Benign

*The present study

Table 2. Recurrence rate of GCTs according to treatment, age, and site of origin.

Variable	Recurrence No. (frequency)	No recurrence No. (frequency)	Unknown No. (frequency)	Total	Length of Follow-uj
Treatment	3 (10%)	19 (63.3%)	8 (26.7%)	30	0-6 y
Total resection	3 (3.7%)	2 (2.5%)	3 (3.7%)	8	0-2 y
Subtotal resection	2 (100%)	0 (0%)	0 (0%)	2	2 y
Other treatment*	0 (0%)	No growth 1 (100%)	0 (0%)	1	2 y
Biopsy and observation					
Age, y	1/6	4/22	3/11	39	_
< 35	5/6	18/22	8/11	39	
≥35					
Site of origin	2 (18%)	5 (45.5%)	7 (63.6%)	14	unknown-6 y
Inferior orbit	1 (50%)	1 (50%)	0 (0%)	2	unknown-1 y
Inferomedial orbit	0 (0%)	1 (33.3%)	2 (66.7%)	3	unknown-4y
Inferolateral orbit	1 (16.7%)	4 (66.7%)	1 (16.7%)	6	unknown-2y
Superior orbit	1 (25%)	3 (75%)	0 (0%)	4	6m-8y
Medial orbit	0 (0%)	3 (100%)	0 (0%)	3	2-3y
Retrobulbar	0 (0%)	1 (100%)	0 (0%)	1	2y
Orbital apex	0 (0%)	1 (100%)	0 (0%)	1	6m
Inferior, medial, lateral orbit	0 (0%)	1 (100%)	0 (0%)	1	15m
Superiolateral orbit	0 (0%)	1 (100%)	0 (0%)	1	2у
Orbital apex	1 (50%)	1 (100%)	1 (50%)	1	2y
Orbital fissure	-	0/2		2	2y 9m
Total	6	22	11	39	_

* Radiotherapy and chemotherapy in combination with surgical treatment.

4. DISCUSSION

We have presented a case of GCT within the right orbit in a 55-year-old woman, along with a review of 38 cases in the recent literature [4, 6, 14 - 37, 40]. In the case presented, the tumor was successfully resected with no recurrence or postoperative sequelae during the 18 months of follow-up. Physical examination revealed no other abnormalities or visual disturbances. Slit-lamp biomicroscopy showed a subconjunctival mass adjacent to the right inferior rectus muscle. In this case report, a pre-surgical biopsy was necessary to differentiate between a benign and a malignant lesion. In the literature, other lesions such as lymphoma, lacrimal cyst, meningioma, schwannoma, and glioma might be considered as differential diagnoses to GCT in this area [4, 5]. In the present study, the patient was referred with a 2-year history of swelling at the lateral border of the right eye without any other symptoms. Previous case reports and case series on GCT of the orbit showed that the most common symptoms were diplopia (55%) and proptosis (21%), the mean duration of symptoms being 15.6 months (range 1-72 months) (Table 1).

MRI is superior to CT-scan for evaluation of ocular

muscles and soft tissue within the orbit in relation to the tumor mass [18]. The present case showed characteristic features of GCT on MRI: An oval lesion with circumscribed borders which was isointense to gray matter relative to extraocular muscles on T1-weighted images and hypointense on T2weighted images relative to fat, and showed strong contrast enhancement. CT-scan and MRI reveal information such as tumor size, extent of the tumor, and metastatic spread. These modalities cannot differentiate between GCT and other benign or malignant tumors of the orbit.

Histological analysis of a tumor is regarded as the gold standard for distinguishing malignant tumors from benign. In the literature, malignant presentation accounts for approximately.

1-3% of all GCTs [18]. Fanburg-Smith *et al.*, put forward six histological criteria for malignant diagnosis: (1) necrosis, (2) spindling, (3) vesicular nuclei with large nucleoli, (4) increased mitotic activity (> 2 mitoses per 10 high-power fields at $200 \times$ magnification), (5) high nuclear to cytoplasmic ratio, and (6) pleomorphism [12]. The presence of three or more of these criteria confirms the diagnosis of malignant lesion. In the

case of pleomorphism only, without any of the other criteria, the tumor is classified as benign. We found a homogeneous population of large round tumor cells with small nuclei and abundant eosinophilic granular cytoplasm, infiltrating dense fibroconnective tissue. There were no signs of cell atypia, cell pleomorphism, necrosis, or increased mitotic activity. This is important to consider during the pre-surgical evaluation and highlights the importance of excisional biopsy in treatment strategies for GCT. In the present literature review, four of 39 GCTs in the orbit were malignant (10.5%), which is a considerably higher frequency of MGCT than previously reported from other sites of the body.

The immunohistochemical characteristics of GCTs have been discussed in the literature and their probable origin from Schwann cells has also been considered [8, 17, 38]. These tumors are positive for expression of protein S-100, which supports the neural origin of GCTs [19]. Furthermore, it has been found that the granular cells are also positive for inhibin-a (a peptide hormone that participates in the regulation of the pituitary gland) and CD68 (a macrophage marker) [39]. Expression of CD68 in GCTs is related to the intracytoplasmic accumulation of phagolysosomes.

Total surgical removal of the tumor with tumor-free margins is the optimum treatment option. This may be difficult to achieve in cases with extraocular muscle involvement. In the literature, the most affected extraocular muscles are the inferior rectus (26%) and medial rectus (38%) [4]. At the time of diagnosis, almost 80% of patients show diplopia, and after surgical resection, the diplopia persists in 73% of cases [4, 40]. Previous studies have shown a recurrence rate of 16% for all treatment approaches (Table 2). After total surgical resection and subtotal resection, the recurrence rate has been 10% and 37%, respectively [27]. In the present case, MRI examination showed a solitary soft-tissue mass with involvement of the rectus inferior muscle. The surgical removal of the tumor in our case was challenging, due to the risk of permanent extraocular dysfunction. We removed the tumor with approximately 1 mm of the right lateral border of the inferior rectus muscle. This was necessary to avoid recurrence, and when there is diplopia various strabismus procedures would have to be used for primary ocular alignment.

MGCTs are rare, and only a few cases have been reported in the literature. Fanburg-Smith *et al.* presented 28 cases of MGCT and found local recurrences in 32% and metastases in 50% of the cases [12]. Eleven of the 28 patients with MGCT (39%) died of the disease after a median time interval of 3 years. Again, these findings highlight the importance of excisional biopsy for correct diagnosis and treatment strategies. In malignant cases, monotherapy with pazopanib (a tyrosine kinase inhibitor) in combination with radiotherapy and wide surgical excision of the tumor would be the treatment of choice [19]. However, more studies are needed to confirm these findings.

CONCLUSION

The occurrence of GCT within the orbit is a rare event and a PubMed search gave a total of 39 cases. GCT should be considered in the differential diagnosis of orbital tumors and a biopsy will often be required to exclude malignancy. The choice of treatment for GCTs is complete surgical resection, and the recurrence rate is low.

ETHICS APPROVAL AND CONSENT TO PART-ICIPATE

Not applicable.

HUMAN AND ANIMAL RIGHTS

No animals/humans were used for studies that are the basis of this research.

CONSENT FOR PUBLICATION

Written informed consent was obtained from the patient for her anonymized information to be published in this article.

FUNDING

None.

CONFLICT OF INTEREST

The authors declare no conflict of interest, financial or otherwise.

ACKNOWLEDGEMENTS

Declared none.

REFERENCES

- Jaeger MJ, Green WR, Miller NR, Harris GJ. Granular cell tumor of the orbit and ocular adnexae. Surv Ophthalmol 1987; 31(6): 417-23. [http://dx.doi.org/10.1016/0039-6257(87)90033-6] [PMID: 30 39674]
- [2] Evans M, Chang E, Yu DL, Rao NA. Granular cell tumour: A rare caruncle lesion. Br J Ophthalmol 2006; 90(2): 246-7. [http://dx.doi.org/10.1136/bjo.2005.083790] [PMID: 16424 546]
- [3] Abrikosov AA. Über Myome ausgehend von der quergestreiften willkürlichen Muskulatur. Virchows Arch 1926: 260: 215-33.
- [4] Ribeiro SF, Chahud F, Cruz AA. Oculomotor disturbances due to granular cell tumor. Ophthal Plast Reconstr Surg 2012; 28(1): e23-7.
 [http://dx.doi.org/10.1097/IOP.0b013e3182141c54] [PMID: 214647 81]
- [5] Callejo SA, Kronish JW, Decker SJ, Cohen GR, Rosa RH Jr. Malignant granular cell tumor metastatic to the orbit. Ophthalmology 2000; 107(3): 550-4.
 [http://dx.doi.org/10.1016/S0161-6420(99)00135-9] [PMID: 107118
- 94]
 [6] Salour H, Tavakoli M, Karimi S, Rezaei Kanavi M, Faghihi M. Granular cell tumor of the orbit. J Ophthalmic Vis Res 2013; 8(4): 376-9

[PMID: 24653826]

- [7] Morimura T, Hayashi H, Kohchi N, Ozaki I, Tani E. MR appearance of intraorbital granular cell tumor: A case report. Am J Neuroradiol 1991; 12(4): 714-6. [PMID: 1882750]
- [8] Ghassibi MP, Ulloa-Padilla JP, Dubovy SR. Neural tumors of the orbit: What Is New? Asia Pac J Ophthalmol (Phila) 2017; 6(3): 273-82.

[http://dx.doi.org/10.22608/APO.2017157] [PMID: 28558180]

- [9] Silva M, Zambrini EI, Chiari G, et al. Pre-surgical assessment of mandibular bone invasion from oral cancer: Comparison between different imaging techniques and relevance of radiologist expertise. Radiol Med (Torino) 2016; 121(9): 704-10. [http://dx.doi.org/10.1007/s11547-016-0654-1] [PMID: 2726 2579]
- [10] Huang SH, Chien CY, Lin WC, et al. A comparative study of fused FDG PET/MRI, PET/CT, MRI, and CT imaging for assessing surrounding tissue invasion of advanced buccal squamous cell carcinoma. Clin Nucl Med 2011; 36(7): 518-25. [http://dx.doi.org/10.1097/RLU.0b013e318217566f] [PMID: 216370

40 The Open Dentistry Journal, 2019, Volume 13

51]

- [11] Masamatti SS, Gosavi AV. Histopathological study of malignant oral tumous: A five-year study. Int J Sci Stud 2016; 4: 30-4.
- [12] Fanburg-Smith JC, Meis-Kindblom JM, Fante R, Kindblom LG. Malignant granular cell tumor of soft tissue: Diagnostic criteria and clinicopathologic correlation. Am J Surg Pathol 1998; 22(7): 779-94. [http://dx.doi.org/10.1097/00000478-199807000-00001] [PMID: 96693 41]
- Karamchandani JR, Nielsen TO, van de Rijn M, West RB. Sox10 and S100 in the diagnosis of soft-tissue neoplasms. Appl Immunohistochem Mol Morphol 2012; 20(5): 445-50.
 [http://dx.doi.org/10.1097/PAI.0b013e318244ff4b] [PMID: 224953 77]
- [14] Rodríguez-Ares T, Varela-Durán J, Sánchez-Salorio M, Varela-Nuñez R, Capeans-Tomé C, Urdiales-Viedma M. Granular cell tumor of the eye (myoblastoma): Ultrastructural and immunohistochemical studies. Eur J Ophthalmol 1993; 3(1): 47-52. [http://dx.doi.org/10.1177/112067219300300109] [PMID: 838 7364]
- [115] Yang D, McLaren S, Van Vliet C, deSousa JL, Gajdatsy A. Progressive orbital granular cell tumour associated with medial rectus. Orbit 2017; 36(5): 356-8.
 [http://dx.doi.org/10.1080/01676830.2017.1337181] [PMID: 287002 58]
- [16] Ulivieri S, Muscas G, Lavalle L, *et al.* Granular cell tumor of the orbit: Pathological features and treatment. J Neurosurg Sci 2017; 61(3): 342-3.
 - [PMID: 28417615]
- [17] Zhang ML, Suarez MJ, Bosley TM, Rodriguez FJ. Clinicopathological features of peripheral nerve sheath tumors involving the eye and ocular adnexa. Hum Pathol 2017; 63: 70-8.
- [http://dx.doi.org/10.1016/j.humpath.2017.02.006] [PMID: 28 235631]
 Yuan WH, Lin TC, Lirng JF, Guo WY, Chang FP, Ho DM. Computed tomography and magnetic resonance imaging findings of intraorbital granular cell tumor (Abrikossoff's tumor): A case report. J Med Case Reports 2016: 10(1): 119.
 - [http://dx.doi.org/10.1186/s13256-016-0896-5] [PMID: 271 76551]
- [19] Morita S, Hiramatsu M, Sugishita M, et al. Pazopanib monotherapy in a patient with a malignant granular cell tumor originating from the right orbit: A case report. Oncol Lett 2015; 10(2): 972-4. [http://dx.doi.org/10.3892/ol.2015.3263] [PMID: 26622607]
- [20] Germano D, Elbadawy HM, Ponzin D, Ferro D, Priore L. Surgical excision of orbital progressive granular cell tumour. Case Rep Ophthalmol Med 2015; 2015: 420490. [http://dx.doi.org/10.1155/2015/420490] [PMID: 26090251]
- [http://dx.doi.org/10.1177/1971400915576657] [PMID: 259 63156] [22] Fernandes BF, Belfort Neto R, Odashiro AN, Pereira PR, Burnier MN
- Jr. Clinical and histopathological features of orbital granular cell tumor: Case report. Arq Bras Oftalmol 2012; 75(2): 137-9. [http://dx.doi.org/10.1590/S0004-27492012000200014] [PMID: 227608 08]
- [23] Guerriero S, Giancipoli G, Sborgia A, Fiore MG, Rossi R, Piscitelli D. Orbital granular cell tumor in a patient with Churg Strauss syndrome: The importance of biopsy. Orbit 2011; 30(1): 30-3. [http://dx.doi.org/10.3109/01676830.2010.535645] [PMID: 212810 77]
- [24] Golio DI, Prabhu S, Hauck EF, Esmaeli B. Surgical resection of locally advanced granular cell tumor of the orbit. J Craniofac Surg 2006; 17(3): 594-8.
 [http://dx.doi.org/10.1097/00001665-200605000-00037]
 [PMID:

167702 06]

 [25] Ahdoot M, Rodgers IR. Granular cell tumor of the orbit: magnetic resonance imaging characteristics. Ophthal Plast Reconstr Surg 2005; 21(5): 395-7.
 [http://dx.doi.org/10.1007/01.iop.0000172102.56711.c2]

[http://dx.doi.org/10.1097/01.iop.0000173193.56711.e2] [PMID: 162347 12]

- [26] Allaire GS, Laflamme P, Bourgouin P. Granular cell tumour of the orbit. Can J Ophthalmol 1995; 30(3): 151-3. [PMID: 7627903]
- [27] McNab AA, Daniel SE. Granular cell tumours of the orbit. Aust N Z J Ophthalmol 1991; 19(1): 21-7.
- [http://dx.doi.org/10.1111/j.1442-9071.1991.tb00317.x] [PMID: 16455 57]
- [28] Moseley I. Granular cell tumour of the orbit: Radiological findings. Neuroradiology 1991; 33(5): 399-402.
- [http://dx.doi.org/10.1007/BF00598611] [PMID: 1749468]
- [29] Dolman PJ, Rootman J, Dolman CL. Infiltrating orbital granular cell tumour: A case report and literature review. Br J Ophthalmol 1987; 71(1): 47-53.

[http://dx.doi.org/10.1136/bjo.71.1.47] [PMID: 3028469]

- [30] Ueda N, Yoshida A, Yokota T, Mochizuki T, Fukunishi R. Granular cell tumor of the orbit. Appl Pathol 1986; 4(3): 179-85. [PMID: 3036188]
- [31] Singleton EM, Nettleship MB. Granular cell tumor of the orbit: A case report. Ann Ophthalmol 1983; 15(9): 881-3. [PMID: 6318639]
- [32] Karcioglu ZA, Hemphill GL, Wool BM. Granular cell tumor of the orbit: Case report and review of the literature. Ophthalmic Surg 1983; 14(2): 125-9.
 [PMID: 6302618]
- [33] Drummond JW, Hall DL, Steen WH Jr, Maxey SA. Granular cell tumor (myoblastoma) of the orbit. Arch Ophthalmol 1979; 97(8): 1492-4.

[http://dx.doi.org/10.1001/archopht.1979.01020020154014] [PMID: 223530]

[34] Müller W, Dahmen HG. Granular cell tumor of the optic nerve. Albrecht Von Graefes Arch Klin Exp Ophthalmol 1978; 207(3): 181-8.

[http://dx.doi.org/10.1007/BF00411052] [PMID: 213985]

- [35] González-Almaraz G, de Buen S, Tsutsumi V. Granular cell tumor (myoblastoma) of the orbit. Am J Ophthalmol 1975; 79(4): 606-12. [http://dx.doi.org/10.1016/0002-9394(75)90800-4] [PMID: 16 4119]
- [36] Dunnington JH. Granular cell myoblastoma of the orbit. Arch Ophthalmol 1948; 40(1): 14-22.
 [http://dx.doi.org/10.1001/archopht.1948.00900030017002] [PMID: 18110004]
- [37] Hsu SH, Fu KC, Pang SH. Granular cell myoblastoma of the orbit. Chin Med J 1955; 73(5): 436-40.
 [PMID: 13277044]
- [38] Rejas RA, Campos MS, Cortes AR, Pinto DD, de Sousa SC. The neural histogenetic origin of the oral granular cell tumor: An immunohistochemical evidence. Med Oral Patol Oral Cir Bucal 2011; 16(1): e6-e10.

[http://dx.doi.org/10.4317/medoral.16.e6] [PMID: 20526269]

- [39] Le BH, Boyer PJ, Lewis JE, Kapadia SB. Granular cell tumor: immunohistochemical assessment of inhibin-alpha, protein gene product 9.5, S100 protein, CD68, and Ki-67 proliferative index with clinical correlation. Arch Pathol Lab Med 2004; 128(7): 771-5. [PMID: 15214825]
- [40] Poyraz CE, Kiratli H, Söylemezoğlu F. Granular cell tumor of the inferior rectus muscle. Korean J Ophthalmol 2009; 23(1): 43-5. [http://dx.doi.org/10.3341/kjo.2009.23.1.43] [PMID: 193374 79]

© 2019 Abtahi et al.

This is an open access article distributed under the terms of the Creative Commons Attribution 4.0 International Public License (CC-BY 4.0), a copy of which is available at: (https://creativecommons.org/licenses/by/4.0/legalcode). This license permits unrestricted use, distribution, and reproduction in any medium, provided the original author and source are credited.