

CLINICAL TRIAL STUDY

Magnetic Resonance Imaging (MRI) findings of Cervical Spine Derangement (CSD) among Iraqi Working Dentists

Ghassan Abdulateef Abbas Al Shammari¹, Sattar Razzaq Al-Esawi¹, Abbas Taher^{2,*} and Ammar H Albujeer³

¹Department of Diagnostic Imaging, Al sader Teaching Hospital, Kufa, Najaf, Iraq ²Department of OMF Surgery, Faculty of Dentistry, The Islamic University, Najaf, Iraq ³Nab'a Al-Hayat Foundation for Medical Sciences and Health Care, Najaf, Iraq

Abstract:

Objective:

To assess the cervical spine derangement among working dentists using MRI in order to establish a relationship between job parameters and cervical derangement changes.

Methods:

A cross-sectional study was carried out at the MRI unit of Al-Sader Medical city of Al Najaf health directorate from June 2015 to December 2016. The involved 43 working dentist volunteers of varying age and sex, who underwent an MRI of their cervical spine.

Results:

The MRI was normal in 16 (37.3%) and abnormal in 27 (62.8%) participants. The abnormality was due to cervical spine spondylitis changes.

Conclusion:

Intervertebral Discs (IVD) degeneration was the most frequent finding, followed by IVD herniation.

Keywords: Cervical, Work, Dentist, MSD, Occupation, MRI, Younge.

Article History	Received: November 11, 2019	Revised: February 03, 2020	Accepted: February 11, 2020

1. INTRODUCTION

Recently, research based on surveys suggested the prevalence of Musculoskeletal Diseases (MSDs) in dental professionals, with respect to the cervical, shoulder, and/or lumbar region [1 - 5] The unsuitable posture has a greater contribution to developing such a muscular imbalance [5 - 9]. Work-related MSDs have shown an increasing incidence among dental professionals, and thus, proved to be one of the major occupational hazards for them [4, 11 - 14] More than 86.7% of dental professionals are suffering from MSDs affecting the neck and shoulder regions. They usually complain of neck and shoulder ache [15]

The development of various diagnostic techniques like MRI has been a prime encouragement for researchers to look

into such cervical changes among medical professionals. This is because MRI is very safe, non-invasive, and highly sensitive for detecting changes in the skeletal structures like Cervical Spondylotic Changes (CSC), in both symptomatic and asymptomatic patients. Thus, MRI can detect early stages of disc degeneration and has been a preferred method of choice in assessing disc integrity in clinically symptomatic individuals [3, 4, 10].

The predisposing risk factors for cervical spine changes include the nature of work, posture of the individual, age factor, gender, any medical history of trauma in the cervical region, genetic factor, smoking, and so on [14].

1.1. Anatomy of the Cervical Spine

Cervical spines constitute the upper segment of the vertebral column which extends from base of the skull to the thorax. There are seven vertebrae, namely C1- C7, with the primary function of skull support and brain and spinal cord

^{*} Address correspondence to this author at the Dept of OMF Surgery, Faculty of Dentistry, The Islamic University, Najaf, Iraq; E-mail: kufa54@gmail.com

maintenance in their relative positions [22].

1.2. MRI of Cervical Spines

MRI is a non-invasive technique that uses non-ionising electromagnetic radiation waves [26].

Age-related changes in the Intervertebral Discs (IVDs):

Decrease in the T2 signal of IVD is age-related. It predisposes to CSC in the discs such as loss in disc height, disc herniation, and annular tears as compared to normal aging discs [12].

Pathophysiology of CSC disease [25]:

1. Disc height loss causing stress on the facet and neurocentral joints,

- 2. Exaggerated joint motion with facet joint disease,
- 3. Instability of spine with arthritis,
- 4. Hypertrophy of joint capsule, and
- 5. Posterior ligament hypertrophy.

Thus, the study aims at assessing the cervical spine derangement among dental professionals using MRI in order to establish a relationship between job parameters and cervical derangement changes.

2. MATERIALS & METHODS

A cross-sectional study was carried out at the MRI unit of Al-Sader Medical city of Al Najaf health directorate during an 18 months period, *i.e.* June - 2015 to December -2016. This involved 43 working dentist volunteers of varying age and sex, who underwent an MRI of their cervical spine (Fig. 1).

All the volunteers gave their consent to participate in this study and completed a questionnaire prior to the MRI investigation. The questionnaire included details like their name, gender, weight, height, years of work, hours of daily work, work posture, previous medical history of trauma in the cervical region, previous MRI investigations, any systemic disease(s) or any problem(s) interfering with the MRI test (Fig. 1; Table 1 and Appendices A and B).

2.1. Inclusion Criteria

Any working dentist was included in this study whether they had symptoms or not. The symptoms included neck pain, upper limb radiculopathy, headache, trouble walking, etc.

2.2. Exclusion Criteria

Anyone who underwent previous surgery or significant trauma to the cervical spine or who contraindicated to MRI reports were excluded from the study.

All volunteer dentists were examined by Philips, Achieva, 1.5 tesla model 2010 MRI machine. The examination was done in the supine position with the RF coil under the neck. The protocols used were: sagittal T1W image, which is produced using a spin-echo (SE) sequence. This included a short echo time (TE < 30 ms), short repetition time (TR 300-700 ms), axial and Sagittal T2 weighting with a repetition time (TR 2000-3000 ms) and long echo time (TE 80 ms). All the results were reviewed by specialists in Diagnostic Radiology, experts in cervical changes and neuro-imaging.

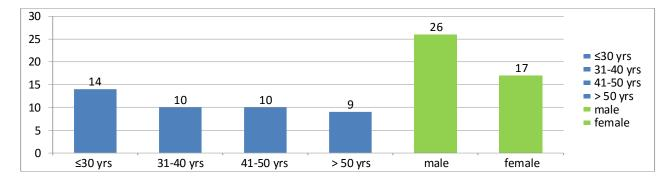

Fig (1). Age and Gender distribution.

Table 1. Volunteers and their medical history.

Variable	Variable			
BMI	Normal	8	18.6	
	Overweight	23	53.5	
	Obese	8	18.6	
	Morbid obesity	4	9.3	
Loss of sphincters control due to neurological causes	Yes	0	0.0	
	No	43	100	
Smoking	Yes	2	4.6	
	No	41	95.4	

(Table 1) cont.....

Variable		No.	%
Family history of cervical spine spondylitis	Yes	9	20.9

2.3. Study Findings

The data collected from the questionnaires stated that 13 professionals had more than 20 years of experience, followed by 9 having 16-20 years of experience, 5 having 11-15 years, 13 having 6-10 years, and 3 having ≤ 5 years of experience. Out of this, 26 professionals worked 4-6 h per day and 5 worked more than 6 h a day. The specialty, posture of work, and other additional things have been clearly stated in Table **2**. The table data stated that the maximum respondents were general dental practitioners (20 of them). of 43 respondents, 33 had twisted work posture, and around 81.4% of respondents used suntem chair type.

2.4. MRI Data Interpretation:

Disc degeneration was assessed in T2W images according to the grading system by Lloydine J. Jacobs *et al.* for each level alone from C2-C7 levels. Grade zero and one disc degeneration was considered to be normal while grade two and three were considered as abnormal.

Loss of disc height was assessed subjectively in comparison with higher normal levels and divided into 4 grades from 0-4 meaning 0-25%, 25-50%, 50-75%, and 75-100%.

Osteophytes were considered to be any osseous protrusion from the vertebral body outside its normal borders in anterior or posterior directions. The posterior part was divided into central or paracentral osteophytes, which were observed in T1W and T2W images in axial and sagittal views.

Disc herniation was considered as any protrusion of non-

osseous disc material beyond borders of the endplate of the adjacent vertebral body, and classified as follows:

- Disc bulge when more than 50% of disc circumference was seen,
- Disc protrusion when less than 50% of disc circumference was seen with a wider base than tip,
- Disc extrusion when less than 50% of circumference was seen with a narrower base than tip.

These protrusions were classified as central, paracentral, foraminal, or extraforaminal (far lateral) according to its relationship with the spinal cord in the axial plane. Central protrusions were opposite to the middle third of the cord, paracentral was opposite to the lateral third, foraminal against neural foramen, and extraforaminal (far lateral) protrusions lateral to the cord Some of the examples can be viewed in (Fig 2).

Twenty-seven (62.8%) respondents showed at least a single positive MRI change and 16 (37.3%) showed normal MRI. Positive MRI findings are mainly seen in males accounting for 17 (39.5%) participants, while females were 10 (23.2%). Negative findings were also more common in males than in females (Fig 3). All the findings were due to degenerative disc disease.

The most frequent MRI finding was disc degeneration seen in 27 respondents (62.8%), followed by disc herniation seen in 19 (44.2%). Only the degenerative type of spinal canal stenosis was seen. It was seen in 6 (14%) participants. The most frequently affected level was C5-6 (Table 3). C5-6 level was the most frequently affected level.

Table 2. Specialty, posture positions, types of chairs used, and additional hobbies of the dental professionals.

Variables	-	No.	%
Specialty	General dental practitioners	20	46.5
-	Surgeons	10	23.3
-	Resident	1	2.3
-	Other*	12	27.9
Work posture	Neutral	10	23.3
-	Twisted	33	76.7
Type of chair	Suntem	35	81.4
-	Other**	8	18.6
	Yes	17	39.5
Has a dental assistant	No	18	41.8
	Not always	8	18.6
Instrument accessibility	Easily accessible	31	72
	Difficultly accessible	12	28
Additional works burden neck (reading, using PC or mobile phone and sewing)	Yes	12	28
	No	31	72

* Other specialty and work types include orthodontics, conservative dentistry, dental radiology, operative radiology, and paediatric dentistry. **Other types of dental chairs included: CS 5001, Yaboshi, Electrica, Morita, Automatic, and Karyo types of dental chair trademarks.

Al Shammari et al.

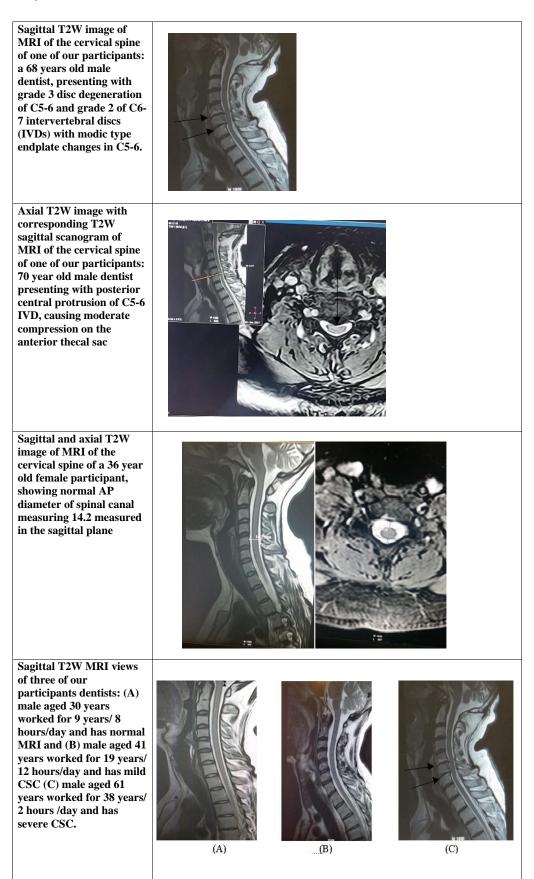

Fig. (2). MRI images of the cervical spine with cervical spine changes.

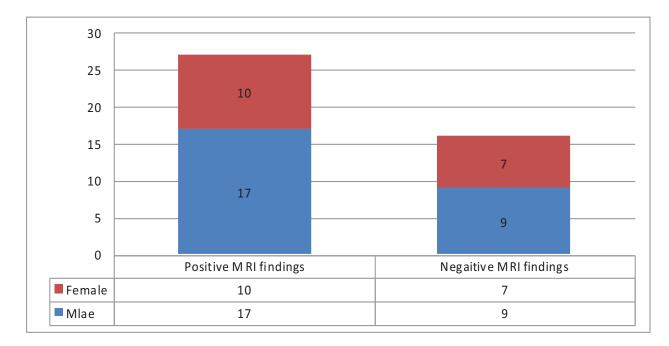

Fig (3). Details of participants with positive and negative MRI findings distributed by gender.

Correlation between MRI findings and demographic characteristics:

(1) Age was significantly correlated with CSC (P value= 0.003) (Table 4).

(2) Gender showed no significant correlation with CSC, although some CSCs were seen more frequently in males (8 of them showed herniation plus disc degeneration), but it did not reach values to be statistically significant (P value= 0.6).

(3) Also, CSCs were seen more frequently in participants who worked in twisted posture but it did not reach values to be statistically significant.

(4) BMI and positive family history of CSCs showed a significant correlation (Table 4).

Table 3. Distribution of MRI findings by levels.

There was also a significant correlation between CSC and increased years of work while there was no statistically significant correlation with increased hours of daily work (Tables 5 and 6).

But after adjustment of age, gender, and body mass index, there was no correlation between years of work and MRI changes, which stated that the changes could be due to the ageing process rather than dental work as shown in this study (Appendix C). There was no statistically significant correlation between symptoms and MRI changes as shown in Table 7. No significant correlation was found between CSC and work posture, type of dental chair or presence or absence of assistants and the details have been presented in Appendices D-G.

Variables	No (n = 43)	%	Most frequently level affected
IVD degeneration	27	62.8	C5-6
Disc herniation	19	44.2	C5-6
Posterior osteophyte	27	62.8	C5-6
Degenerative spinal canal stenosis and spinal cord compression	6	18	C5-6
Ligamentum flavum hypertrophy	14	32.6	C5-6

Table 4. Correlation between MRI findings and demographic characteristics.

Finding	-	Age	BMI	Family history
loss of disc height level(s)	R*	-	0.361	-
	P*	-	0.007	-
Disc bulge	R	0.377	-0.323	0.304
	Р	0.005	0.017	0.025

132 The Open Dentistry Journal, 2020, Volume 14

(Table 4) cont.....

Finding	-	Age	BMI	Family history
Paracentral protrusion	R	-	-	-
	Р	-	-	-
foraminal protrusion	R	1.000	-1.000	-1.000
	Р	0.001	0.001	0.001
Ligamentum flavum hypertrophy	R	-	0.643	-
	-	-	0.013	-

*P= P.value, R= correlation coefficient.

Table 5. Correlation between MRI changes and daily hours of work.

			Working hours per day						
		< 5		5 - 8		> 8			
		No.	%	No.	%	No.	%	1	
posterior osteophytes	Yes	2	40.0	15	65.2	11	73.3	0.40	
	No	3	60.0	8	34.8	4	26.7		
Disc degeneration	Severe	3	60.0	11	47.8	12	80.0	0.14	
	Mild	2	40.0	12	52.2	3	20.0		
Herniation	Yes	4	80.0	16	69.6	13	86.7	0.47	
	No	1	20.0	7	30.4	2	13.3		

Table 6. Correlation between different MRI findings and years of work.

						Yea	rs of Work					
-			< 5		6 - 10	1	1 - 15	1	6 - 20		> 20	P.value
		No.	%	No.	%	No.	%	No.	%	No.	%	
loss of disc	Yes	1	33.3	1	7.7	0	0.0	1	11.1	5	38.5	0.18
height	No	2	66.7	12	92.3	5	100	8	88.9	8	61.5	0.18
posterior	Yes	1	33.3	5	38.5	3	60.0	7	77.8	12	92.3	0.025
osteophytes	No	2	66.7	8	61.5	2	40.0	2	22.2	1	7.7	0.035
Disc	Yes	1	33.3	3	23.1	2	40.0	7	77.8	13	100.0	0.001
degeneration	No	2	66.7	10	76.9	3	60.0	2	22.2	0	0.0	0.001
Herniation	Yes	2	66.7	7	53.8	4	80.0	7	77.8	13	100.0	0.093
nermation	No	1	33.3	6	46.2	1	20.0	2	22.2	0	0.0	0.095
Foraminal	Yes	2	66.7	1	7.7	0	0.0	0	0.0	0	0.0	0.001
compression	No	1	33.3	12	92.3	5	100.0	9	100.0	13	100.0	0.001
Thecal Sac	Yes	2	66.7	8	61.5	4	80.0	7	77.8	13	100.0	0.19
compression	No	1	33.3	5	38.5	1	20.0	2	22.2	0	0.0	0.19
degenerative spinal canal	Yes	1	33.3	0	0.0	0	0.0	1	11.1	5	38.5	0.061
stenosis	No	2	66.7	13	100.0	5	100.0	8	88.9	8	61.5	0.001
Spinal cord	Yes	1	33.3	0	0.0	0	0.0	1	11.1	4	30.8	0.14
compression	No	2	66.7	13	100.0	5	100.0	8	88.9	9	69.2	0.14

Table 7. Correlation between MRI findings with symptomatic and asymptomatic participants.

Variables			ptomatic n = 28)	Asympto	P. value	
		No.	%	No.	%	
Posterior osteophytes	Yes	19	67.9	9	60.0	0.61
	No	9	32.1	6	40.0]
Disc degeneration	Yes	17	60.7	9	60.0	0.96
	No	11	39.3	6	40.0	
Disc herniation	Yes	23	82.1	10	66.7	0.25
	No	5	17.9	5	33.3	

3. DISCUSSION

This study considered is the first study using MRI to detect cervical changes among working dentists. We could not find any previous similar imaging studies which did an MRI on dental professionals to compare with. However, many clinical studies revealed that MSDs are common among dentists. They have a higher incidence of work-related MSDs than workers of other occupations [1 - 7] `Neck pain and upper limb numbness are the most common symptoms and occur in more than 85% of dentists after they start working [15]

Many dentists or faciomaxillary surgeons, if not all of them, blame their routine dental work as the main cause of their neck pain and/or radiculopathy, which are relatively common symptoms among the dentists. Many of the dentists may seek multiple sick leaves, changing jobs, or even retirement due to ill health. In the latter case, MSDs are the most common causative factor accounting for 55% of all illhealth retirements [9, 18].

CONCLUSION AND FUTURE RECOMMENDATIONS

MRI of cervical spines derangement among working dentists was found to be positive (86%) and all of the changes were related to cervical spine spondylosis. The most common finding is disc degeneration followed by disc herniation. The frequency of CSC distributed by levels, *i.e.* from the most to the least severe levels: C5-6, C4-5, C3-4, and C6-7. There was no statistically significant correlation between symptoms and MRI findings of CSC disc degeneration with and without disc herniation, which significantly increased with an increase in the age in the case of symptomatic as well as asymptomatic participants. There was no overall statistically significant correlation between in symptomatic or asymptomatic participants.

CSC was seen to be significantly correlated with BMI and family history of CSC. No statistically significant correlation was found between years of work and daily hours of work with CSC; however, this result may not reflect the reality, because of the small sample size in this study, which involved more younger participants that responded. No significant correlation was found between CSC and work posture, type of dental chair, or the presence or absence of assistants.

The Current Study Recommends the Following:

APPENDIX A. Questionnairs and consent form.

(1) This study is considered to have the antecedent in studying MRI of cervical spine derangement among working dentists and it is considered to be an evidence-based study.

(2) The authors encourage further studies with a larger sample size.

(3) The authors also recommend preventive strategies for working dentists by adopting neutral body postures, designing the work to allow machinery to perform/assist highly repetitive tasks, and early management of disorders.

ETHICS APPROVAL AND CONSENT TO PARTI-CIPATE

The research has been done according to the approval of the health authority in Najaf hospital, Iraq.

HUMAN AND ANIMAL RIGHTS

No animals were used in this research. All human research procedures followed were in accordance with the ethical standards of the committee responsible for human experimentation (institutional and national), and with the Helsinki Declaration of 1975, as revised in 2013.

CONSENT FOR PUBLICATION

Written informed consent was obtained from each participant prior to the study.

AVAILABILITY OF DATA AND MATERIALS

The authors confirm that the data supporting the findings of this study are available within the article.

FUNDING

None.

CONFLICT OF INTEREST

The author declares no conflict of interest, financial or otherwise.

ACKNOWLEDGEMENTS

We appreciate the hard work of Dr Fatimeh Shimirty and Dr Haider Al Muaala for their assistance in collecting the data and reviewing the study.

QUESTIONERS FOR VO	LNTEER'S WORKING DENTIST	FOR DOING MRI CERV	ICAL SPINE TEST:
Do you l	ave any objection to be one of the v	olunteer for MRI spine tes	it?
Name:	Gender: M F	Age:	Specialty: Dental Student: GDP: Specialist :
Type of work	General Specialty of work: Ortho OM	MF Surgery, Other (Specify	please)
	Have an oriented assistant: YES	NO Not always	
	Posture during work : Norm	nal Twisted	
A	ccessibility to your instruments Easy A	Access Difficult Access	
How many ye	ars you are working in Dentistry: Less	than ten years More than te	en years
Н	ow many days per week you are work	ting 1-2-3-4-6-7 day(s)	

134 The Open Dentistry Journal, 2020, Volume 14

(Crrgpf C) cont.....

	How many hours per day you are working	g (1-5) hours (6-10))hours	
	Additional hobbies burden your neck moveme	nt Yes No if yes spe	ecify please	
	Pleas answer the following	g questions:		
	Question:	No	Comment	
	u have any C/I for taking MRI ,Like ale), Pacemaker or metal object in your body			
	Do you smoke			
Do you have	any family history of cervical spondylosis?			
Do you h	ave any past, present medical problems			
	Do you take any medication ?			
Have you consulted ph	vysician before for neck and /or shoulder symptoms ?			
	Other disease?			
	Symptoms:			
	Do you have any cervical spine Neck ache or stiffness (could be wo Weakness and numbness in the arm Walk trouble Imbalance Headache Grinding and popping sound/feeling Loss of bladder or bowel control(neu Dizziness when tilting h Others	pre during activity) , hand and orfingers g in neck movement rological causes onl	5	
Name	Signature			Date
	Thank you for your	help		•

APPENDIX B. Medical history and related problems.

Variable	No.	%
Medications use	6	14
Consultations for neck problems	10	23.3
Neck pain	28	65.1
Upper limb numbness	17	39.5
Walk troubles	3	6.9
Loss of balance	3	6.9
Headache	17	39.5
Popping	9	20.9
Loss of urine or bowel control	0	0.0
Tingling	7	16.2
Dizziness	6	14
low back pain	7	16.2

APPENDIX C. Correlation of MRI findings with years of work and daily dental work hours, after adjustment for age, gender and BMI, showing no significant correlations.

		Years of Work	Working Hours on the Chair
Posterior osteophytes	R	0.007	-0.035
	Р	0.967	0.833
Herniation	R	0.036	0.071
	Р	0.826	0.667
Degenerative spinal canal stenosis and spinal cord compression	R	-0.026	-0.214
	Р	0.878	0.191

APPENDIX D. Correlation of work posture with CSC.

		Work Posture				р
		1	Neutral (n = 10)	Ти	I	
Posterior osteophytes	Yes	6	60.0%	22	66.7%	0.70
	No	4	40.0%	11	33.3%	
Disc degeneration	Yes	6	60.0%	20	60.6%	0.97
	No	4	40.0%	13	39.4%	
Herniation	Yes	9	90.0%	24	72.7%	0.20
	No	1	10.0%	9	27.3%	0.26

APPENDIX E. Correlation of type of dental chair with CSC.

		Type of Chair				
		Suntem (n = 36)			Р	
Posterior osteophytes	Yes	23	63.9%	5	71.4%	0.70
	No	13	36.1%	2	28.6%	0.70
Disc degeneration	Yes	20	55.6%	6	85.7%	0.14
	No	16	44.4%	1	14.3%	0.14
Herniation	Yes	26	72.2%	7	100.0%	0.63
	No	10	27.8%	0	0.0%	0.05

APPENDIX F. Correlation of the presence of dental assistant with CSC

		Have An Oriented Assistant						Р
		Yes (n = 16)		No (n = 18)		Not Always (n =9)		r
Posterior osteophytes	Yes	10	62.5%	14	77.8%	4	44.4%	0.22
	No	6	37.5%	4	22.2%	5	55.6%	0.22
Disc degeneration	Yes	9	56.3%	12	66.7%	5	55.6%	0.70
	No	7	43.8%	6	33.3%	4	44.4%	0.78
Herniation	Yes	11	68.8%	13	72.2%	9	100.0%	0.16
	No	5	31.3%	5	27.8%	0	0.0%	0.16

APPENDIX G. Correlation of smoking with CSC

		Smoking				
			Yes (n =2)		Р	
Posterior osteophytes	Yes	1	50.0%	27	65.9%	0.65
	No	1	50.0%	14	34.1%	0.05
Disc degeneration	Yes	0	0.0%	26	63.4%	0.073
	No	2	100.0%	15	36.6%	0.075
Herniation	Yes	2	100.0%	31	75.6%	
	No	0	0.0%	10	24.4%	0.43
	No	0	0.0%	9	22.0%	

REFERENCES

- Huang CC, Kuo PJ, Hsu CC, *et al.* Risk for cervical herniated intervertebral disc in dentists: a nationwide population-based study. BMC Musculoskelet Disord 2019; 20(1): 189.
 [http://dx.doi.org/10.1186/s12891-019-2559-3] [PMID: 31054566]
- [2] Finsen L, Christensen H, Bakke M. Musculoskeletal disorders among dentists and variation in dental work. Appl Ergon 1998; 29(2): 119-25. [http://dx.doi.org/10.1016/S0003-6870(97)00017-3] [PMID: 9763237]
- [3] Tirgar A, Javanshir K, Talebian A, Amini F, Parhiz A. Musculoskeletal disorders among a group of Iranian general dental practitioners. J Back Musculoskeletal Rehabil 2015; 28(4): 755-9.

[http://dx.doi.org/10.3233/BMR-140579] [PMID: 25547232]

- [4] Alexopoulos EC, Stathi IC, Charizani F. Prevalence of musculoskeletal disorders in dentists. BMC Musculoskelet Disord 2004; 5: 16.
 - [http://dx.doi.org/10.1186/1471-2474-5-16] [PMID: 15189564]
- [5] Morse T, Bruneau H, Dussetschleger J. Musculoskeletal disorders of the neck and shoulder in the dental professions. Work 2010; 35(4): 419-29.
- [http://dx.doi.org/10.3233/WOR-2010-0979] [PMID: 20448321]
- [6] Modic MT, Masaryk TJ, Mulopulos GP, Bundschuh C, Han JS, Bohlman H. Cervical radiculopathy: prospective evaluation with surface coil MR imaging, CT with metrizamide, and metrizamide

myelography. Radiology 1986; 161(3): 753-9.

[http://dx.doi.org/10.1148/radiology.161.3.3786728] [PMID: 3786728] Dajpratham P, Ploypetch T, Kiattavorncharoen S, Boonsiriseth K.

- [7] Dajpratham P, Ploypetch T, Kiattavorncharoen S, Boonsiriseth K. Prevalence and associated factors of musculoskeletal pain among the dental personnel in a dental school. Journal of the Medical Association of Thailand = Chotmaihet thangphaet 2010; 93(6): 714-21.
- [8] Chowanadisai S, Kukiattrakoon B, Yapong B, Kedjarune U, Leggat PA. Occupational health problems of dentists in southern Thailand. Int Dent J 2000; 50(1): 36-40.
 [http://dx.doi.org/10.1111/j.1875-595X.2000.tb00544.x] [PMID:
 - [http://dx.doi.org/10.1111/j.18/5-595X.2000.tb00544.x] [PMID: 10945178]
- [9] Brown J, Burke F, Macdonald E, Gilmour H, Hill K, Morris A, et al. Dental practitioners and ill health retirement: causes, outcomes and reemployment. British dental journal 2010; 209(5): E7-. [http://dx.doi.org/10.1038/sj.bdj.2010.813]
- [10] Rafie F, Zamani Jam A, Shahravan A, Raoof M, Eskandarizadeh A. Prevalence of upper extremity musculoskeletal disorders in dentists: Symptoms and risk factors J Environ Public Health 2015; 2015
- [11] Muralidharan D, Fareed N, Shanthi M. Musculoskeletal disorders among dental practitioners: does it affect practice? Epidemiology Research International 2013; 2013 [http://dx.doi.org/10.1155/2013/716897]
- [12] Scott E, Forseen M, Neil M, Borden MD. Imaging Anatomy of the Human Spine: demosMEDICAL 2016.
- [13] Stephanie Ryan MM, Stephen Eustace. Anatomy for Diagnostic Imaging. 3rd ed. Elsevier 2011; chapter three: pp. 85-105.
- [14] Alghadir A, Zafar H, Iqbal ZA. Work-related musculoskeletal disorders among dental professionals in Saudi Arabia. J Phys Ther Sci 2015; 27(4): 1107-12.
- [http://dx.doi.org/10.1589/jpts.27.1107] [PMID: 25995567]
 [15] Ohlendorf D, Erbe C, Hauck I, *et al.* Kinematic analysis of work-related musculoskeletal loading of trunk among dentists in Germany. BMC Musculoskelet Disord 2016; 17(1): 427.
 [http://dx.doi.org/10.1186/s12891-016-1288-0] [PMID: 27756271]

- [16] Kumar VK, Kumar SP, Baliga MR. Prevalence of work-related musculoskeletal complaints among dentists in India: a national crosssectional survey. Indian J Dent Res 2013; 24(4): 428-38. [http://dx.doi.org/10.4103/0970-9290.118387] [PMID: 24047834]
- [17] Gupta D, Bhaskar DJ, Gupta KR, et al. Use of complementary and alternative medicine for work related musculoskeletal disorders associated with job contentment in dental professionals: Indian outlook. Ethiop J Health Sci 2014; 24(2): 117-24. [http://dx.doi.org/10.4314/ejhs.v24i2.3] [PMID: 24795512]
- [18] Hodacova L, Sustova Z, Cermakova E, Kapitan M, Smejkalova J. Self-reported risk factors related to the most frequent musculoskeletal complaints among Czech dentists. Ind Health 2015; 53(1): 48-55. [http://dx.doi.org/10.2486/indhealth.2013-0141] [PMID: 25327296]
- [19] Maguire M, O'Connell T. Ill-health retirement of schoolteachers in the Republic of Ireland. Occup Med (Lond) 2007; 57(3): 191-3. [http://dx.doi.org/10.1093/occmed/kqm001] [PMID: 17317705]
- [20] Sether LA, Yu S, Haughton VM, Fischer ME. Intervertebral disk: normal age-related changes in MR signal intensity. Radiology 1990; 177(2): 385-8.
- [http://dx.doi.org/10.1148/radiology.177.2.2217773] [PMID: 2217773]
 [21] Lehto IJ, Tertti MO, Komu ME, Paajanen HE, Tuominen J, Kormano
- MJ. Age-related MRI changes at 0.1 T in cervical discs in asymptomatic subjects. Neuroradiology 1994; 36(1): 49-53. [http://dx.doi.org/10.1007/BF00599196] [PMID: 8107998]
- [22] Martini F OW, Garrison CW, et al. Fundamentals of anatomy & physiology. Prentice Hall College Div ISBN (0130172928)
- [23] Schoenberg SO. Parallel Imaging in Clinical MR Applications. Berlin: Springer-Verlag 2007.
- [http://dx.doi.org/10.1007/978-3-540-68879-2] [24] Scott E, Forseen M, Neil M, Borden MD. Imaging Anatomy of the
- Human Spine: demos Medical 2016.
 [25] Wolfgang Dahnert MD. Radiology Review Manual. 2011; chapter two: pp. 206-8.
- [26] Schoenberg SO. Parallel Imaging in Clinical MR Applications. Berlin:Springer-Verlag 2007.

© 2022 The Author(s). Published by Bentham Open.



This is an open access article distributed under the terms of the Creative Commons Attribution 4.0 International Public License (CC-BY 4.0), a copy of which is available at: https://creativecommons.org/licenses/by/4.0/legalcode. This license permits unrestricted use, distribution, and reproduction in any medium, provided the original author and source are credited.