

The Open Dentistry Journal

Content list available at: https://opendentistryjournal.com



CASE REPORT

Successful Non-surgical Management of a Mandible Fracture Secondary to Medication-related Osteonecrosis of the Jaw: A Unique Case Report

Francesco Bennardo^{1,#}, Caterina Buffone^{1,#}, Leonzio Fortunato^{1,*} and Amerigo Giudice¹

Abstract:

Background:

Medication-related osteonecrosis of the jaw (MRONJ) may be a severe side effect of bone-modifying agents.

Objective:

Pathologic fractures treatment in patients with MRONJ remains challenging. The authors reported a unique case of successful non-surgical management of a mandible fracture secondary to MRONJ.

Mothods.

A 78-year-old osteoporotic woman with a 4-year history of oral bisphosphonate therapy and a compromised dental condition developed an MRONJ-related right mandibular body fracture. Treatment consisted of systemic antibiotic administration (amoxiclav and metronidazole) and chlorhexidine mouthwash.

Results:

Follow-up visits revealed progressive healing of the mandibular fracture with bone callus formation and complete recovery of the ipsilateral lip and chin sensitivity after one year.

Conclusion:

Non-surgical management of pathological fractures related to MRONJ might be of interest in patients that refuse any type of surgery, but preventive measures, such as careful dental examination, should be taken before start antiresorptive therapy and during the treatment. The authors reported the first case in the literature of successful management of a mandibular fracture secondary to MRONJ with only antibiotics and mouthwashes

Keywords: Antibiotic therapy, Mandible fracture, Medication-related osteonecrosis of the jaw, Non-surgical management, ONJ, Osteoporosis, Periodontal disease.

Article History Received: May 19, 2020 Revised: August 26, 2020 Accepted: September 05, 2020

1. INTRODUCTION

Bone-modifying Agents (BMAs), such as bisphosphonates or denosumab, can prevent bone resorption and reduce the risk of skeletal-related events. BMAs are widely used in patients with osteoporosis or metastatic bone disease [1].

Medication-related Osteonecrosis of the Jaw (MRONJ) is a rare infectious complication that can occur in patients with cur-

Tel/Fax: 0039 0961 712 402; E-mail: leo@unicz.it

rent or previous treatment with BMAs or antiangiogenic drugs [1 - 4].

MRONJ is defined as exposed bone or bone that can be probed through an intraoral or extraoral fistula in the maxillofacial region that has persisted for more than eight weeks in patients without a history of radiation therapy to the jaws or obvious metastatic disease to the jaws. MRONJ may develop spontaneously or can be induced by invasive dental procedures [1 - 4].

The MRONJ classifications of the American Association of Oral and Maxillofacial Surgeons (AAOMS) identified three

¹Department of Health Sciences, School of Dentistry, Magna Graecia University of Catanzaro, Catanzaro, Italy

^{*} Department of Health Sciences, School of Dentistry, Magna Graecia University of Catanzaro, Viale Europa – 88100 Catanzaro, Italy;

[#] Contributed equally to this manuscript

stages of disease based on the severity of signs and symptoms: the presence of a pathologic fracture is a specific sign of a stage 3 lesion [3].

The pathophysiology of MRONJ has not been clearly elucidated, but the principal evidence-based mechanisms of pathogenesis include altered angiogenesis and bone remodeling, infectious/inflammatory processes, lack of immune resiliency and soft-tissue toxicity [5, 6].

Long-term therapy with BMAs leads to the accumulation of poor bone healing and micro-damage in the skeleton that could result in complications such as atypical bone fractures [7].

In a recent meeting, a group of researchers of the Workshop of European Task Force on MRONJ highlighted that patients who are receiving BMAs and who present with clinical signs other than probing bone fistula or frank bone exposure (chin or lip numbness, mandible fracture, tooth mobility/loss, unexplained pain or swelling in the oral cavity) continue to remain excluded from MRONJ case definition. At the same time, the authors suggested that the time requirement of an 8-week observation of potential MRONJ manifestation to fit the case definition may no longer be necessary [8].

Many authors have investigated the efficacy of nonsurgical versus surgical treatment of MRONJ: non-surgical treatment may be a valid management option for infection control and symptoms reduction, but the surgical treatment seems to be superior in promoting long-term mucosal healing and in terms of the absence of symptoms or signs indicative of bone necrosis [8 - 10].

We report a case of a 78-year-old osteoporotic woman with a mandible fracture secondary to MRONJ successfully treated with antibiotic therapy alone.

2. CASE REPORT

This case report is presented in accordance with the CARE Guidelines (https://www.care-statement.org/).

A 78-year-old woman was referred to our hospital in March 2019. Her family dentist's prescription indicated swelling of the right side of the face, without a history of recent trauma. In addition, since February 2019, the patient had localized pain in the right mandibular body. Patient's medical records revealed a history of osteoporosis and pathological femoral neck fracture surgically treated by a prosthetic joint replacement 2 years earlier. Her comorbidities included hypercholesterolemia and kidney stones, without a history of smoking. She has a 4-year history of systemic bisphosphonate therapy based on intramuscular administrations of clodronic acid (200 mg/4ml every 15 days) and oral delivery of risedronic acid (35 mg once per week), for the treatment of osteoporosis. The patient underwent an accurate clinical evaluation. At the objective examination, facial asymmetry, crepitation of the mandible bony fragments and difficulty in mouth opening were observed. Extraoral clinical evaluation also revealed swelling and dull pain in the right mandibular side, right lip and chin numbness (Fig. 1A). Intraorally, she had an incomplete occlusion, partially rehabilitated with an upper mobile prosthesis (Fig. 1B). Soft tissue inspection showed pus

draining, fistula and mucosal thickening on top of the lower alveolar ridge. Radiographic examination allowed us to identify a pathologic right mandibular body fracture (Fig. 1C). Bimanual palpation of the fracture site was performed and slight movement evoked. Clinical and radiographical features fulfilled the criteria for the diagnosis of stage 3 MRONJ, according to the AAOMS staging system [3].

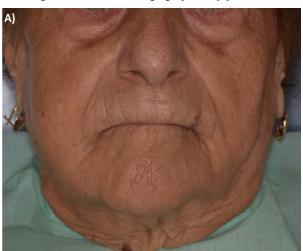

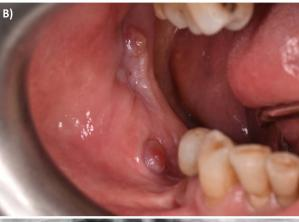

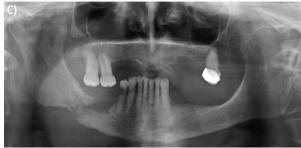

Fig. (1). A) Extraoral view showing facial asymmetry and swelling in the right mandibular side, at the first medical examination. B) Intraoral clinical condition shows the fistula and the mucosal thickening on top of the lower alveolar ridge with pus draining at the first medical examination. C) Radiological imaging shows the right mandibular body fracture before medical therapy.

The patient refused any type of surgical treatment. Therefore, the lack of excessive mobility, which indicated the presence of a stable fracture, suggested susceptibility of a conservative non-surgical approach. Specific informed consent was obtained. Medical treatment was then suggested with

antiseptic mouth rinse (non-alcoholic chlorhexidine 0.12% at least 2 times a day) and systemic antibiotic administration with amoxi/clav 875mg/125mg (Augmentin, GlaxoSmithKline, Verona, Italy) 2 times a day and metronidazole 500 mg (Flagyl, Zambon, Vicenza, Italy) 3 times a day for 4 weeks. The patient was discharged with strict advice to maintain a liquid diet for 4 weeks, accurate oral hygiene, non-wearing of her dentures. A tight follow-up has been scheduled for the first 4 weeks. During follow-up visits, the focus was on swelling, pain, sensory deficits and on mucosa status. After one month, her symptoms diminished, and the intraoral fistula improved. Therefore, given the patient symptoms decreased, we have chosen to continue antibiotic therapy for another 4 weeks. Fortunately, she exhibited good adherence to the medical treatment and the follow-up was done at 2, 6 and 12 months.

During the 6-month follow-up, a three-dimensional radiographic check through a Cone Beam CT was taken to evaluate the mandible condition and an initial spontaneous bone healing was seen compared to the initial situation (Fig. 2).

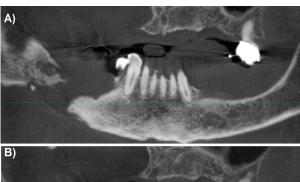

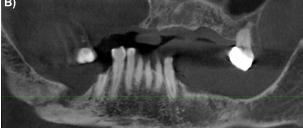

Fig. (2). (A) Cone Beam CT at baseline and (B) at the 6 months follow-up visit.

The 1-year follow-up visit revealed the healing of the mandibular fracture with bone regeneration, recovery of the mandible body continuity and bone callus formation (Fig. 3). The patient was functionally performing with a regular buccal opening, in the absence of any sensory deficits.

3. DISCUSSION

Osteoporosis is defined as a disease characterized by low bone mass and microarchitectural deterioration of bone tissue, leading to enhanced bone fragility and a consequent increase in fracture risk [11]. Treatment with BMAs reduces the risk of spontaneous fractures of postmenopausal osteoporosis through its influence on osteoclast-mediated bone resorption [12].

In the present case, an underlying pre-existing dental infection led to progressive mandibular necrosis in an osteoporotic patient treated with *per os* bisphosphonates for 4 years. Disease progression resulted in a pathological fracture of

the mandible. Furthermore, the chin numbness was a warning sign of MRONJ, as previously described in the literature [13]. The patient's reluctance to surgery obliged the authors to nonsurgical management with antibiotic therapy and chlorhexidine mouthwash for two months with stable healing after one year of follow-up.

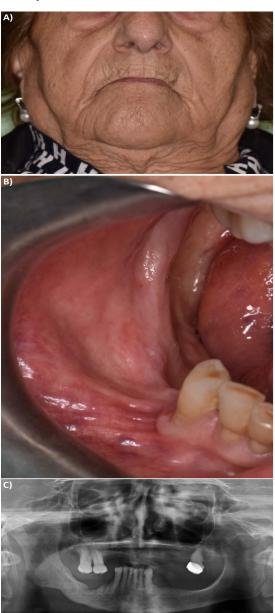

Fig. (3). (A) Extraoral and (B) intraoral view at the 12 months. (C) Radiological imaging shows complete healing in the fracture site.

Prevention and control of the risk factors are fundamental to avoid MRONJ. Therefore, in order to establish a proper multidisciplinary approach in patients at risk, dental screening should be made an indispensable requirement for clinicians [3, 4, 8, 9].

According to the literature, there are robust evidences that an appropriate risk stratification of MRONJ based on dental procedure to be performed and dose, type and administration route of BMAs are essential. Usually, high-dose BMAs administered to cancer patients with metastases are associated with a higher risk of MRONJ development as compared to low-dose therapy given to osteoporotic patients. Furthermore, the risk of developing MRONJ after tooth extraction might be related to an underlying pre-existing periodontal infection rather than to the tooth extraction per se [8]. For patients taking BMAs *per os* for the treatment of osteoporosis, the risk of MRONJ is approximately 0.15% [14].

CONCLUSION

In the literature, there are some studies about the effect of BMAs treatment on fracture healing. A study by Tatli et al., evaluating the effect of zoledronate on mandibular fracture healing in a rabbit model, demonstrates that systemic administration of zoledronic acid accelerates and improves bone fracture healing in the maxillofacial region [15].

Although there is a reference position paper on the diagnostic, staging and treatment criteria of MRONJ [3], strategies for the prevention and management of this disease remain among the most discussed topics in the literature [1, 8, 9].

Recent literature reported that "best results for treating MRONJ grade III were achieved with an extensive bony resection up to the viable bleeding margins, with or without a microvascular flap reconstruction", while conservative therapy alone would not be recommended, "except in patients that are ineligible for any kind of surgery" [10]. Complementary treatments to surgery, such as the use of autologous platelet concentrates, laser surgery, autofluorescence, ozone-therapy, hormonal therapy with teriparatide (only in osteoporotic patients) were studied to improve tissue healing and reduce recurrences [16 - 20].

To authors' knowledge, this is the first case reported in the literature of successful non-surgical management of a mandibular fracture secondary to MRONJ with only systemic antibiotic therapy. This case report does not prove that non-surgical management could be the treatment of choice for stage III MRONJ, but our result could arouse great interest. It is also important to underline the correlation between the failure to adopt preventive measures and MRONJ. A review of the AAOMS classification has been suggested by several authors [1, 8]. Indications for intake, time and route of administration of BMAs should be considered in the classification of MRONJ patients. In addition, new guidelines are needed to indicate dental treatments to be performed as primary prevention in patients before, during and after the BMAs administration.

LIST OF ABBREVIATIONS

BMAs = Bone-Modifying Agents

MRONJ = Medication-Related Osteonecrosis of the Jaw

AAOMS = American Association of Oral and Maxillofacial Surgeons

ETHICS APPROVAL AND CONSENT TO PARTICIPATE

Not applicable.

HUMAN AND ANIMAL RIGHTS

Not applicable.

STANDARD OF REPORTING

CARE guidelines and methodology were followed.

CONSENT FOR PUBLICATION

Specific informed consent was obtained.

AVAILABILITY OF DATA AND MATERIALS

The data that support the findings of this study are available from the corresponding author, [L.F], upon reasonable request.

FUNDING

This research did not receive any specific grant from funding agencies in the public, commercial, or not-for-profit sectors.

CONFLICT OF INTEREST

The authors declare no conflict of interest, financial or otherwise.

ACKNOWLEDGEMENTS

Declared none.

REFERENCES

- Fusco V, Santini D, Campisi G, et al. Comment on medication-related osteonecrosis of the jaw: MASCC/ISOO/ASCO clinical practice guideline summary JCO Oncol Pract 2020; 16(3): 142-5.
 [http://dx.doi.org/10.1200/JOP.19.00645]
- [2] Bennardo F, Buffone C, Giudice A. New therapeutic opportunities for COVID-19 patients with Tocilizumab: Possible correlation of interleukin-6 receptor inhibitors with osteonecrosis of the jaws. Oral Oncol 2020; 106104659 [http://dx.doi.org/10.1016/j.oraloncology.2020.104659] [PMID: 32209313]
- [3] Ruggiero SL, Dodson TB, Fantasia J, et al. American Association of Oral and Maxillofacial Surgeons position paper on medication-related osteonecrosis of the jaw--2014 update. J Oral Maxillofac Surg 2014; 72(10): 1938-56.
 - [http://dx.doi.org/10.1016/j.joms.2014.04.031] [PMID: 25234529]
- [4] Nicolatou-Galitis O, Schiødt M, Mendes RA, et al. Medication-related osteonecrosis of the jaw: definition and best practice for prevention, diagnosis, and treatment. Oral Surg Oral Med Oral Pathol Oral Radiol 2019; 127(2): 117-35. [http://dx.doi.org/10.1016/j.oooo.2018.09.008] [PMID: 30393090]
- [5] Chang J, Hakam AE, McCauley LK. Current understanding of the pathophysiology of osteonecrosis of the jaw. Curr Osteoporos Rep 2018; 16(5): 584-95. [http://dx.doi.org/10.1007/s11914-018-0474-4] [PMID: 30155844]
- [6] Fortunato L, Bennardo F, Buffone C, Giudice A. Is the application of platelet concentrates effective in the prevention and treatment of medication-related osteonecrosis of the jaw? A systematic review. J Craniomaxillofac Surg 2020; 48(3): 268-85. [http://dx.doi.org/10.1016/j.jcms.2020.01.014] [PMID: 32063481]
- [7] Sánchez A, Blanco R. Osteonecrosis of the jaw (ONJ) and atypical femoral fracture (AFF) in an osteoporotic patient chronically treated with bisphosphonates. Osteoporos Int 2017; 28(3): 1145-7. [http://dx.doi.org/10.1007/s00198-016-3840-z] [PMID: 27866217]
- [8] Schiodt M, Otto S, Fedele S, et al. Workshop of European task force on medication-related osteonecrosis of the jaw-Current challenges. Oral Dis 2019; 25(7): 1815-21. [http://dx.doi.org/10.1111/odi.13160] [PMID: 31325201]
- [9] Otto S, Pautke C, Van den Wyngaert T, Niepel D, Schiødt M. Medication-related osteonecrosis of the jaw: Prevention, diagnosis and

- management in patients with cancer and bone metastases. Cancer Treat Rev 2018; 69: 177-87.
- [http://dx.doi.org/10.1016/j.ctrv.2018.06.007] [PMID: 30055439]
- [10] Jasper V, Laurence V, Maximiliaan S, Ferri J, Nicot R, Constantinus P. Medication-related osteonecrosis of the jaw (MRONJ) stage III: conservative and conservative surgical approaches versus an aggressive surgical intervention: A systematic review. J Craniomaxillofac Surg 2020; (20): S1010-5182.

 [http://dx.doi.org/10.1016/j.jcms.2020.02.017]
- [11] Dempster DW, Lindsay R. Pathogenesis of osteoporosis. Lancet 1993; 341(8848): 797-801. [http://dx.doi.org/10.1016/0140-6736(93)90570-7] [PMID: 8096008]
- [12] Kanis JA, Cooper C, Rizzoli R, Reginster JY. European guidance for the diagnosis and management of osteoporosis in postmenopausal women. Osteoporos Int 2019; 30(1): 3-44. [http://dx.doi.org/10.1007/s00198-018-4704-5] [PMID: 30324412]
- [13] Fortunato L, Amato M, Simeone M, Bennardo F, Barone S, Giudice A. Numb chin syndrome: A reflection of malignancy or a harbinger of MRONJ? A multicenter experience. J Stomatol Oral Maxillofac Surg 2018; 119(5): 389-94. [http://dx.doi.org/10.1016/j.jormas.2018.04.006] [PMID: 29680775]
- [14] Gaudin E, Seidel L, Bacevic M, Rompen E, Lambert F. Occurrence and risk indicators of medication-related osteonecrosis of the jaw after dental extraction: a systematic review and meta-analysis. J Clin Periodontol 2015; 42(10): 922-32. [http://dx.doi.org/10.1016/j.jebdp] [PMID: 26362756]
- [15] Tatli U, Ustün Y, Kürkçü M, et al. Effects of zoledronic acid on

- healing of mandibular fractures: an experimental study in rabbits. J Oral Maxillofac Surg 2011; 69(6): 1726-35. [http://dx.doi.org/10.1016/j.joms.2010.07.063] [PMID: 21256644]
- [16] Giudice A, Barone S, Giudice C, Bennardo F, Fortunato L. Can platelet-rich fibrin improve healing after surgical treatment of medication-related osteonecrosis of the jaw? A pilot study. Oral Surg Oral Med Oral Pathol Oral Radiol 2018; 126(5): 390-403. [http://dx.doi.org/10.1016/j.oooo.2018.06.007] [PMID: 30108028]
- [17] Ohbayashi Y, Iwasaki A, Nakai F, Mashiba T, Miyake M. A comparative effectiveness pilot study of teriparatide for medication-related osteonecrosis of the jaw: daily versus weekly administration. Osteoporos Int 2020; 31(3): 577-85. [http://dx.doi.org/10.1007/s00198-019-05199-w] [PMID: 31768589]
- [18] Bennardo F, Bennardo L, Del Duca E, et al. Autologous platelet-rich fibrin injections in the management of facial cutaneous sinus tracts secondary to medication-related osteonecrosis of the jaw. Dermatol Ther (Heidelb) 2020; 33(3)e13334 [http://dx.doi.org/10.1111/dth.13334] [PMID: 32219975]
- [19] Giudice A, Bennardo F, Barone S, Antonelli A, Figliuzzi MM, Fortunato L. Can autofluorescence guide surgeons in the treatment of medication-related osteonecrosis of the jaw? A prospective feasibility study. J Oral Maxillofac Surg 2018; 76(5): 982-95. [http://dx.doi.org/10.1016/j.joms.2017.10.024] [PMID: 29175416]
- [20] de Souza Tolentino E, de Castro TF, Michellon FC, et al. Adjuvant therapies in the management of medication-related osteonecrosis of the jaws: Systematic review. Head Neck 2019; 41(12): 4209-28. [http://dx.doi.org/10.1002/hed.25944] [PMID: 31502752]

© 2020 The Author(s). Published by Bentham Open.



This is an open access article distributed under the terms of the Creative Commons Attribution 4.0 International Public License (CC-BY 4.0), a copy of which is available at: https://creativecommons.org/licenses/by/4.0/legalcode. This license permits unrestricted use, distribution, and reproduction in any medium, provided the original author and source are credited.