252
 The Open Orthopaedics Journal, 2018, 12, 252-260

 BENTHAM OPEN
 The Open Orthopaedics Journal

 Content list available at: www.benthamopen.com/TOORTHJ/
DOI: 10.2174/1874325001812010252
 The Open Orthopaedics Journal

RESEARCH ARTICLE Hemidystrophic Thorax Mimicking Scoliosis

Hans-Rudolf Weiss^{*} and Sarah Seibel

Physical Medicine and Rehabilitation, Chiropractor, Gesundheitsforum Nahetal, Alzeyer Str. 23, D-55457, Gensingen, Germany

Received: May 5, 2018

Revised: June 22, 2018

Accepted: June 25, 2018

Abstract:

Background:

We regularly use Angle of Trunk Rotation (ATR) measurements for scoliosis screening and also for clinical follow-up of our scoliosis patients under treatment. In some patients, when ATR measurements exceed the screening threshold but without a significant degree of curvature on the X-ray (Cobb angle), a Hemidystrophic Thorax (HDT) is diagnosed. The purpose of this paper was to present a case series of patients with this kind of thoracic deformity because this may be mimicking scoliosis to a significant degree.

Materials and Methods:

This case series is a consecutive series of patients where the first author detected a hemidystrophic thorax instead of or in combination with scoliosis. A 3D scan of the trunk was made and adjusted to the coordinates in order to achieve an upright orientation of the upper trunk. The scan was scaled in order to determine certain anatomic landmarks, as performed in preparation for bracing. The scan was cut horizontally at the xiphoid level and the plane at this level was analysed visually in order to detect deformations that were different to the typical scoliotic deformations in the horizontal plane.

Results:

Seven cases were analysed and described in more detail.

Conclusion:

The condition of HDT may lead to significant rib humps that mimic scoliosis. According to our case series, mild scoliosis can also be associated with HDT. HDT, according to the cases presented in this study, seems to be a relatively benign deformity. Long-term observations are necessary before a final conclusion can be drawn with respect to prognosis.

Keywords: Hemidystrophic thorax, Thoracic deformities, Scoliosis, Scoliotic deformity, ATR, Cobb angle.

1. INTRODUCTION

Pectus Excavatum (PE), Pectus Carinatum (PC), Poland Syndrome (PS), Sunken Chest Deformity (SCD), Barrel Chest Deformity (BCD), Body Builder Deformity (BBD), and Long Upper Chest Wall (LCW) are Chest Wall Deformities (CWDs) that are documented in the literature [1].

PE is the most common congenital chest wall deformity, accounting for over 90% of all chest wall deformities [2]. PE, a deformity of the anterior chest wall, is characterized by a depression in the lower sternum and adjacent ribs. The deformity may be symmetrical or asymmetrical [3]. An infant may have the deformity at birth or develop it later during childhood [3].

^{*} Address correspondence to this author at the Gesundheitsforum Nahetal, Alzeyer Str. 23, D-55457, Gensingen, Germany; Tel: ++49 (0)6727 894040; Fax: ++49 (0)6727 8940429; E-mail: hr.weiss@skoliose-dr-weiss.com

Hemidystrophic Thorax

The second most common deformity of the anterior chest wall is PC, also called pigeon chest. It is a diverse deformity and may be symmetric or asymmetric [4].

CWDs can be diagnosed using a 3D body scanner, CT scans or MRI [5, 6].

PS [7, 8] is a rare congenital anomaly described first in 1897 by Alfred Poland and is characterized by the partial or complete absence of the pectoralis major muscle, ipsilateral symbrachydactyly and is occasionally associated with other malformations of the anterior chest wall and breast.

Mild to moderate CWDs may be left without treatment or can be treated conservatively with different braces. The most important treatment indication is because CWD may affect the physical and psychological development of the patient [9].

Treatment of CWDs may be conservative [10, 11] or surgical [9]. Major adverse outcomes of chest wall surgery may be underreported [12].

Breast asymmetry is a common concern in young female patients with scoliosis. The majority of patients with significant scoliosis experience breast asymmetry of up to 21% in addition to their scoliosis-related CWD [13, 14].

A scoliotic CWD, unlike PE or PC, does not only concern the anterior chest wall but is an expression of thoracic torsion due to the scoliotic torsion of the spine and adjacent ribs (Fig. 1). Typically, we find a rib hump dorsally on the convex side of the curvature when the thoracic spine is affected and a lumbar hump dorsally on the convex side of a lumbar curve when the lumbar spine is affected. When thoracic scoliosis is analysed more closely using a 3D scan of the trunk, we typically find a rotation of the trunk backward on the rib hump side and a rotation forward on the thoracic concave side (Fig. 2).

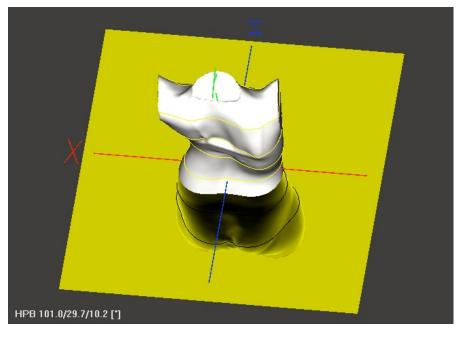

Fig. (1). The scoliotic CWD is an expression of thoracic torsion due to scoliotic deformity of the spine and adjacent ribs. This is a case with severe thoracic scoliosis (65° Cobb) with a huge rib hump.

The dorsal rib hump and the dorsal lumbar hump can be measured using a scoliometer (Orthopedic Systems Inc., Hayward, CA). Today, some apps for mobile phones are available to measure the angle of trunk rotation (ATR)/Angle of Trunk Inclination (ATI) (Fig. 3) [15]. These tools are also used in scoliosis screening. The Scoliosis Research Society task force suggested that a measure between 5 and 7 degrees be used as the screening threshold [15, 16]. Beyond this threshold, an X-ray of the spine is indicated [16].

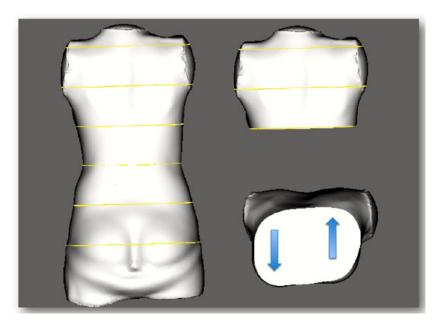

Fig. (2). In thoracic scoliosis, we typically find a rotation of the trunk backwards on the rib hump side and a rotation forward on the thoracic concave side (see arrows). This is a case of thoracic scoliosis with a 40° Cobb.

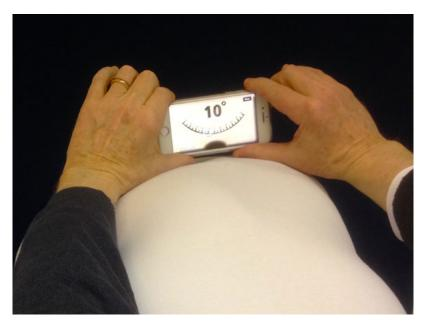

Fig. (3). Some apps for mobile phones are available to measure the angle of trunk rotation (ATR)/angle of trunk inclination (ATI). These tools are also used in scoliosis screening.

We regularly use ATR measurements for scoliosis screening and also for clinical follow-up of our scoliosis patients under treatment [17]. We have found in some patients ATR measurements that exceed the screening threshold but without a significant degree of curvature on the X-ray (Cobb angle). Therefore, the first author re-examined these patients more closely with respect to the ventral side of the thorax. In all of these patients, by inspection, the clinical picture was different to the typical scoliotic deformity. Different anterior/posterior measurements were found when the two hemithoraces were compared with each other. The purpose of this paper was to present a case series of patients with this kind of thoracic deformity because this may mimic scoliosis to a significant degree.

2. MATERIALS AND METHODS

All of the cases described here had been referred to the first author for suspicion of scoliosis. Neither in the patient histories nor during clinical inspection there were any signs of other malformations or syndromes (*e.g.* PS, Klippel-

Hemidystrophic Thorax

Trenaunay-Weber syndrome) evident. The dorsal rib hump was the only visible clinical sign. All patients otherwise seemed healthy.

This case series was a consecutive series of patients where the first author detected a hemidystrophic thorax (HDT) instead or in combination with scoliosis.

A 3D scan of the trunk was made and adjusted to the coordinates in order to achieve an upright orientation of the upper trunk. The scan was scaled in order to determine certain anatomic landmarks, as performed in preparation for bracing. The scan was cut horizontally at the xiphoid level and the plane of this level was analysed visually in order to detect deformations that were different to the typical scoliotic deformations in the horizontal plane (Fig. 2).

3. CASES

- 1. (U.S.): A 10-year-old boy with an ATR of 6-7°; clinically, there was no significant lateral deviation. Diagnosis: Scoliotic posture, thoracic deformity diagnosed clinically. However, on the scan, no real HDT was diagnosed. Therefore, the final diagnosis was just a scoliotic posture. No X-ray was made (Fig. 4).
- (B.N.): A 14-year-old boy with an ATR of 5° at the first presentation (5/17). Clinically, there was a small lateral deviation with decompensation to the left but a rib hump on the right. Diagnosis: Scoliotic posture, HDT. No X-ray was made. There was an increase in ATR to 8° at the second presentation (9/17) but stable at the third presentation (1/18) when the pictures were made (Fig. 5).
- 3. (J.J.): An 8-year-old girl presenting with an early onset scoliosis of 26° thoracic and 22° lumbar (9/16), a thoracic ATR of 10° and a lumbar of 5°. Brace treatment was initiated. The brace was outgrown quickly so a new night-time brace was prescribed on 1/17 with a Cobb angle of 18° thoracic and 11° lumbar. At the presentation on 8/17, there was no significant lateral deviation visible clinically nor in the Formetric surface topography scan. Therefore, a closer investigation of the thorax was performed clinically and an HDT was diagnosed. The thoracic ATR at that time was 11° and lumbar ATR was 3°. The brace treatment was commenced at this time. At the last presentation (12/17), the thoracic ATR was 10° and the lumbar was 2°. The 3D scan on the picture was made at this time (Fig. 6).
- 4. (L.J.): An 11-year-old boy presenting with an early onset scoliosis of 20° thoracic curve and 10° lumbar curve (8/16). Thoracic and lumbar ATR were 10° and 2°, respectively. Physiotherapy was initiated as there was no sign of maturation yet (Tanner 1). After 13 months (9/17), thoracic and lumbar ATR had progressed to 13° and 3°, respectively. A new X-ray showed no progression of the curve with a Cobb angle of 17° for the thoracic curve and 9° for the lumbar curve. A night-time brace was initiated at that time because of an increasing rib hump. At the last follow-up (12/17), the thoracic ATR had reduced to 10° and the lumbar ATR to 0° and an HDT was diagnosed at that time (Fig. 7).
- 5. (H.L.): An 11-year-old girl presenting with a scoliotic posture with a Cobb angle on the X-ray of 10° for the thoracic area and 10° for the lumbar area (4/16) and an HDT was diagnosed. Thoracic ATR was 10° initially. The condition was stable on 8/16. At the next presentation (2/17), the thoracic ATR had increased to 14° and the lumbar ATR to 5° on the same side as the thoracic. An X-ray was made showing a Cobb angle of 13° for the thoracic area and 18° for the lumbar area and Risser type 0. A night-time Chêneau-style CAD brace was prescribed. At the next follow-up (5/17), the thoracic ATR was significantly reduced to 8° and the lumbar ATR to 4°. At the follow-up on 9/17, ATR had increased again, despite brace wearing, to 10° and 7°. A short-term follow-up on 10/17 showed a stable condition. Finally on 1/18, the thoracic ATR had increased drastically to 17° and the same side lumbar ATR to 10° while the X-ray showed a thoracic Cobb angle of 11° and a lumber Cobb angle of 9° only (Fig. 8).
- 6. (M.E.): The first presentation on 9/13 was described with a thoracic Cobb angle of 18° and a lumbar Cobb angle of 13° and a thoracic ATR of 9° and a lumbar ATR of 0°. Diagnosis: Early onset scoliosis starting at 7 years of age. A night-time brace was prescribed. There was a constant reduction over the next two years with an increase back to 8° thoracic at the age of 9 (8/15). A new night-time brace was prescribed and ATR reduced to 4° again. ATR increased to 8° by 3/17 with a new X-ray showing a Cobb angle of only 13°. HDT was detected on 6/17.



Fig. (4). Scan of a 10-year-old boy with an ATR of 6–7 despite no significant lateral deviation clinically.

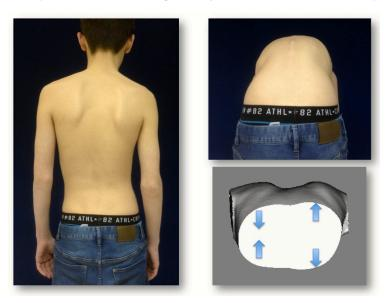

Fig. (5). Scan and clinical picture including forward bending test of a 14-year-old boy with an ATR of 8° showing a typical hemidystrophic thorax.

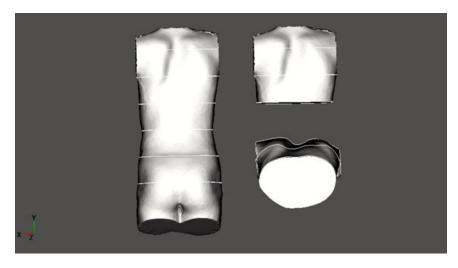

Fig. (6). Scan of a 10-year-old girl with a thoracic ATR of 10° and a lumbar ATR of 2°.

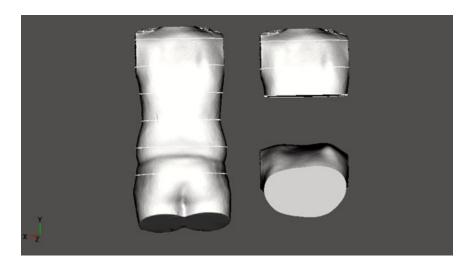

Fig. (7). Scan of a 13-year-old boy with a thoracic ATR of 10° and a lumbar ATR of 0° and a hemidystrophic deformity of the thorax.

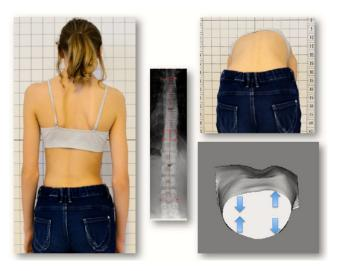

Fig. (8). Scan and clinical picture including a forward-bending test of a 13-year-old girl with a thoracic ATR of 17° and 10° same side lumbar while the X-ray showed Cobb angles of only 11° for thoracic and 9° for lumbar.

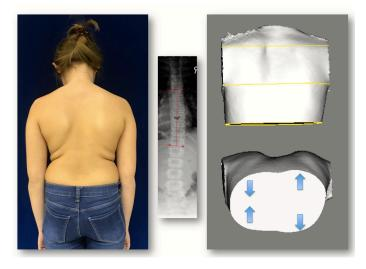

Fig. (9). Scan and clinical picture of an adolescent girl with an ATR of 10° and a Cobb angle of 11° only. Therefore, no correlation was found between the development of the Cobb angle and of ATR.

258 The Open Orthopaedics Journal, 2018, Volume 12

A follow-up was made over one year without bracing and ATRs were between 6 and 7°.

On 2/18, an increase in ATR to 10° with a new X-ray showed a Cobb angle of only 11° . Therefore, no correlation was found between the development of the Cobb angle and of ATR (Fig. 9).

Case 7 (S.R.): An almost 13-year-old girl presented (2/18) with a thoracic ATR of 8° and a thoracic Cobb angle of 21° and lumbar Cobb angle of 17°, Risser 0. Diagnosis: Scoliosis, thoracic deformity. Brace treatment was initiated. An HDT was diagnosed (Fig. **10**).



Fig. (10). A nearly 13-year-old girl presented (2/18) with a thoracic ATR of 8° and a Cobb angle of 21° for the thoracic area and 17° for the lumbar area and Risser type 0.

4. DISCUSSION

As has been shown in this case series, an HDT was found in patients with slight scoliosis and in cases without scoliosis (Cobb angle of 10° or less). The threshold of an ATR of 5-7° usually corresponds to a Cobb angle above 10° in the X-ray. In the experience of the first author, an ATR of 7° may correspond to a Cobb angle exceeding 20°, which in the immature patient, may be a bracing indication.

The curves of the HDT patients, however, have been shown to be relatively small. Only two patients from our series had a curve exceeding 20°. This fact makes it reasonable to assume that an HDT may lead to mild lateral deformities of the spine.

As HDT has not been found in major curves ($> 30^\circ$) under brace treatment, we would not assume that the condition leads to severely progressive curves.

In one of our cases (Case 5), HDT led to a significant thoracic deformity with an ATR of 17°, which usually corresponds to a Cobb angle on the X-ray exceeding 45°. In this case, the first author is currently discussing with the patient and her mother about a special brace to address this deformity. In the mid-term, the other cases seem relatively benign.

While Ho *et al.* describe thickness variations between the left and right sides of the trunk at different regions including the thorax [18] a systematic description of HDT as to our knowledge has not been found as of yet. HDT seems to be a rare condition, which is not yet extensively described in the literature. Therefore, it seems important, especially for the scoliosis specialist, to know this condition in order to allow safe guidance of patients with this condition and avoid discussions about scoliosis surgery.

Within this small sample of patients with HDT, a vast progression of the thoracic deformity in combination with a simultaneous reduction in the spinal deformity was found in one case. More information and longer follow-up periods are needed. Only with the end growth results can final conclusions be drawn.

CONCLUSION

The condition of HDT may lead to significant rib humps, which mimic scoliosis. According to our case series, mild scoliosis can also be associated with HDT. HDT, according to the cases presented in this study, seems to be a relatively

Hemidystrophic Thorax

benign deformity. Long-term observations are necessary before a final conclusion can be drawn with respect to prognosis.

ETHICS APPROVAL AND CONSENT TO PARTICIPATE

Not applicable.

HUMAN AND ANIMAL RIGHTS

No animals/humans were used for studies of this research.

CONSENT FOR PUBLICATION

Written informed consent for publication of the patients information (X-rays, photos, records, *etc.*) has been obtained from both the patients and their parents.

CONFLICT OF INTEREST

The authors declare no conflict of interest, financial or otherwise.

ACKNOWLEDGEMENTS

HRW provided the draft and did the literature review. SS was responsible for achieving the patient's consent for participation in this study and has made the scans described herein. The paper has been edited by Cambridge Editing GmbH.

REFERENCES

- Ors S. Incidence and classification of chest wall deformities in breast augmentation patients. Aesthetic Plast Surg 2017; 41(6): 1280-90.
 [http://dx.doi.org/10.1007/s00266-017-0953-5] [PMID: 28779411]
- Shaalan AM, Kasb I, Elwakeel EE, Elkamali YA. Outcome of surgical repair of Pectus Excavatum in adults. J Cardiothorac Surg 2017; 12(1):
 72.

[http://dx.doi.org/10.1186/s13019-017-0635-z] [PMID: 28851442]

- [3] Sharma G, Bhimji SS. Pectus Excavatum. StatPearls [Internet]. Treasure Island (FL): StatPearls Publishing In: 2018.
- Yuksel M, Lacin T, Ermerak NO, Sirzai EY, Sayan B. Minimally invasive repair of pectus carinatum. Ann Thorac Surg 2018; 105(3): 915-23. [http://dx.doi.org/10.1016/j.athoracsur.2017.10.003] [PMID: 29325984]
- Lain A, Garcia L, Gine C, Tiffet O, Lopez M. New methods for imaging evaluation of chest wall deformities. Front Pediatr 2017. [http://dx.doi.org/10.3389/fped.2017.00257]
- [6] Dore M, Triana Junco P, Bret M, *et al.* Advantages of cardiac magnetic resonance imaging for severe pectus excavatum assessment in children. Eur J Pediatr Surg 2018; 28(1): 34-8.
 [http://dx.doi.org/10.1055/s-0037-1604427] [PMID: 28759900]
- [7] Benzalim M, Berghalout L, Elfakir S, Jalal H. Poland syndrome: About a case and review of the literature. Pan Afr Med J 2017. 5; 26: 12. [http://dx.doi.org/10.11604/pamj.2017.26.12.11222.]
- [8] Dolas SC, Poovamma CU, Prema M, Khandelwal R, Pais AV, Kaul A. Poland's syndrome: A case report with review of literature regarding management. Breast Dis 2014; 34(3): 121-5. [http://dx.doi.org/10.3233/BD-130361] [PMID: 24254443]
- Shaalan AM, Kasb I, Elwakeel EE, Elkamali YA. Outcome of surgical repair of Pectus Excavatum in adults. J Cardiothorac Surg 2017; 12(1): 72.
 [http://dx.doi.org/10.1186/s13019-017-0635-z] [PMID: 28851442]
- [10] Haje SA, Haje DP. Tratamento conservador e reabilitação de pacientes com deformidades pectus: Uma experiência de 29 anos. Medicina de Reabilitação 2007; 26(1): 1-6.
- Weiss HR, Werkmann M. Treatment of pectus carinatum with a brace a case report. Scoliosis 2012; 7(1): 18. [http://dx.doi.org/10.1186/1748-7161-7-S1-P18] [PMID: 23098059]
- [12] Hebra A, Kelly RE, Ferro MM, Yüksel M, Campos JRM, Nuss D. Life-threatening complications and mortality of minimally invasive pectus surgery. J Pediatr Surg 2017; S0022-3468(17): 30461-X. [Epub ahead of print] [http://dx.doi.org/10.1016/j.jpedsurg.2017.07.020.]
- [13] Ramsay J, Seoud L, Barchi S, *et al.* Assessment of breast asymmetry in adolescent idiopathic scoliosis using an automated 3D body surface measurement technique. Spine Deform 2017; 5(3): 152-8.
 [http://dx.doi.org/10.1016/j.jspd.2017.01.001] [PMID: 28449957]

260 The Open Orthopaedics Journal, 2018, Volume 12

- [14] Shi B, Mao S, Sun X, et al. Both bilateral breast volume discrepancy and asymmetric anterior chest wall shape contribute to the unsightly breast contour in female right thoracic idiopathic scoliosis. Clin Spine Surg 2017; 30(4): E344-50. [http://dx.doi.org/10.1097/BSD.0000000000128] [PMID: 28437336]
- [15] Driscoll M, Fortier-Tougas C, Labelle H, Parent S, Mac-Thiong JM. Evaluation of an apparatus to be combined with a smartphone for the early detection of spinal deformities. Scoliosis 2014; 9: 10. [http://dx.doi.org/10.1186/1748-7161-9-10] [PMID: 25075208]
- [16] Richards BS, Vitale MG. Statement: Screening for idiopathic scoliosis in adolescents: An information statement. J Bone Joint Surg Am 2008; 90(1): 195-8.
 [10] 102 102 (JDE Science) (

[http://dx.doi.org/10.2106/JBJS.G.01276.]

- [17] Weiss HR, Lehnert-Schroth C, Moramarco M, Moramarco K. Schroth therapy advancements in conservative scoliosis treatment lambert academic publishing (LAP), saarbruecken, 1st international edition.
- [18] Ho C, Parent EC, Watkins E, *et al.* Asymmetry assessment using surface topography in healthy adolescents. Symmetry (Basel) 2015; 7(3): 1436-54.

[http://dx.doi.org/10.3390/sym7031436]

© 2018 Weiss and Seibel.

This is an open access article distributed under the terms of the Creative Commons Attribution 4.0 International Public License (CC-BY 4.0), a copy of which is available at: (https://creativecommons.org/licenses/by/4.0/legalcode). This license permits unrestricted use, distribution, and reproduction in any medium, provided the original author and source are credited.