1874-3129/20

22



CASE REPORT

Multiple Hepatic Micro-Hypodensities as a Presenting Sign in Systemic Lupus Erythematosus- A Case Report

Samarth Mathapathi^{1,*} and Michael Preziosi¹

¹Department of Internal Medicine, Scripps Clinic-Green Hospital, California, USA

Abstract: Systemic Lupus Erythematosus (SLE) is a chronic multisystemic inflammatory disorder that can present with a wide array of signs and symptoms. Hepatic involvement is commonly limited to a subclinical biochemical transaminitis while clinically significant liver disease is rare. A case of a 22-year-old female who presented with abdominal pain, fevers, arthralgia, and several hepatic hypodense lesions with normal liver function tests is reported in this study. She failed to improve with antibiotics and infectious workup was largely unrevealing. She was found to have a positive ANA, high titers of anti-double-stranded DNA antibody, and was ultimately diagnosed with new-onset SLE with hepatic aseptic micro-abscesses. Her symptoms were self-limiting, and she was later started on a low-dose prednisone taper and hydroxychloroquine. This case demonstrates that hepatic involvement, despite normal liver function tests, should be considered in SLE patients presenting with abdominal pain.

Keywords: SLE, Transaminitis, Hepatic vasculitis, Aseptic micro-abscess, Abdominal pain, Anti-dsDNA.

Article HistoryReceived: April 02, 2020Revised: June 09, 2020Accepted: June 19, 2020)
--	---

1. INTRODUCTION

Systemic Lupus Erythematosus (SLE) is a complex chronic inflammatory disorder often with multi-organ involvement. The underlying etiology is unknown, and pathophysiology involves the production of several pathological auto-antibodies. Any organ system from musculoskeletal, renal, cutaneous, cardiovascular, hematological, and CNS has known to be affected in SLE. Gastrointestinal (GI) involvement has been described in various forms, from enteritis and protein-losing enteropathy to small bowel obstruction [1 - 3]. The most common hepatic injury in SLE is a subclinical transaminitis in either hepatocellular or cholestatic patterns [2 - 5]. Here, a case of a young woman with normal liver function tests presenting with multiple hepatic lesions directly related to an initial presentation of SLE, is reported.

2. CASE PRESENTATION

A 22-year-old female presented to the emergency room with abdominal pain and headache. Her symptoms began ten days ago with sharp, non-radiating right upper quadrant abdominal pain that progressively worsened to 7/10 in severity. There was no association with food intake, loss of appetite, diarrhea, nausea, or vomiting. She denied any change in bowel

* Address correspondence to this author at the Department of Internal Medicine, Scripps Clinic-Green Hospital, California, United States; E-mail: mathapathi.samarth@scrippshealth.org habits or characteristics. Three days after the onset of pain, she developed several symptoms a sore throat with multiple painful oral ulcers, diffuse arthralgia, non-productive cough, intermittent fevers up to 102° F, and a 15lb weight loss in the last two months. She denied any Raynaud's phenomenon, joint swelling, or skin changes. She reported a history of occasional painful vaginal ulcers in the past and noticed them a few days prior that seemed to have resolved. She was previously tested for sexually transmitted diseases and was found to be negative for HSV, gonorrhea/chlamydia, and HIV.

Four days before admission, she presented to local urgent care and was diagnosed with an acute viral syndrome. She was started on amoxicillin/clavulanic acid for a possible developing bacterial respiratory infection. Other than an improvement in her oral ulcers, she denied any change in her symptoms and represented to the emergency room for ongoing abdominal pain and a new frontal headache. The headache was constant and minimally responsive to acetaminophen. She had no associated vision/hearing changes, vertigo, auras, and this was not like her baseline migraines.

Her medical history was notable for migraines, as mentioned above, and she had a strong family history of autoimmunity. Her father had Grave's disease, and mother and maternal aunt had SLE. She was sexually active and used barrier contraception with a monogamous partner. She denied any recent travel, new or undercooked foods, sick contacts, significant smoking, alcohol use, or illicit drug use.

Her initial vital signs were: blood pressure of 115/76 mmHg, heart rate of 75, temperature of 36.8 °C, respiratory rate of 18 breaths/min, and oxygen saturation of 97% on room air. She appeared non-toxic, well-nourished, and welldeveloped. No oral or genital ulcers were observed. The cardiac and pulmonary exam was unremarkable. An abdominal exam was notable for normoactive bowel sounds and moderate-severe right upper quadrant tenderness without any rebound tenderness, distention, palpable masses, or hepatosplenomegaly. There were no rashes, jaundice, or skin pallor. There was no palpable lymphadenopathy. The musculoskeletal exam was also unremarkable with an intact range of motion and no extremity edema, synovitis, or weakness. There was no palpable nuchal rigidity, and Brudzinski's and Kernig signs were negative. The remainder of the exam was also unremarkable.

The initial differential focused on an infectious etiology. Pertinent results are noted in Tables 1-3. No table labs were: serum white blood cell count 12.5 K/mcL, hemoglobin 12.0 g/dL, platelets 262 K/mcL, creatinine of 0.7 mg/dL, aspartate aminotransaminase 25 U/L, alanine aminotransaminase 12 U/L, total bilirubin 0.4 mg/dL, partial thromboplastin time 12.6 seconds, international normalized ratio 1.1, albumin 4.1 g/dL and total protein of 7.4 g/dL. Microscopic urinalysis was notable for no proteins/casts, 3-5 WBC/HPF, small leukocyte esterase, negative nitrites, and negative for urine hCG. Since she also complained of a new headache, we performed a lumbar puncture. The results are as follows: CSF protein 13 mg/dL, glucose 62 mg/dL, cell count with 1 nucleated cell and 93 red blood cells/mcL, and a negative gram stain. MRI of her brain and cervical spine did not reveal any concerning findings.

-	Result (ref range)	-	Result (ref range)
WBC	12.5 K/mcL (3.4-11 K/mcL)	Albumin	4.1g/dL (3.5-5 g/dL)
Hgb	12.0 g/dL (11.9-15.3 g/dL)	Total Protein	7.4 g/dL (6.3-8.2 g/dL)
MCV	86 fL (81-100 fL)	ALP	49 U/L (38-126 U/L)
Plt	262 K/mcL (150-425 K/mcL)	AST	25 U/L (14-36 U/L)
Abs Lymphocyte	1.25 K/mcL (0.9-3.10 L/mcL)	ALT	12 U/L (<35 U/L)
Abs Neutrophil	10.32 K/mcL (1.5-7.4K/mcL)	Total bilirubin	0.4 mg/dL (0.2-1.3mg/dL)
Na+	140 mmol/L (137-145 mmol/L)	Urine Pregnancy	Negative
K+	4.0 mmol/L (3.5-5.1 mmol/L)	Urine WBC	3-5/HPF
BUN	7 mg/dL (7-17 mg/dL)	Urine leukocyte esterase	Small
Cr	0.7 mg/dL (0.5-1.0 mg/dL)	Urine Nitrite	Negative
Calcium	8.9 (8.4-10.2 mg/dL)	Urine Protein/Casts	Negative
LDH	334 U/L (313-618 U/L)	РТ	11.8 sec (9.4-11.6 sec)
CSF glucose	62 mg/dL (40-70 mg/dL)	INR	1.1 (0.9-1.1)
CSF cell count	1 nucleated cell, 93 RBC (< 11/mcL)	CSF gram stain	Negative
CSF Protein	13 mg/dL (12-60 mg/dL)		

Table 1. Selected results of the initial diagnostic workup.

Hgb=hemoglobin. MCV= mean corpuscular volume. Plt=platelet count. Abs lymphocyte=absolute lymphocyte count. Abs neutrophil=absolute neutrophil count. Na+=sodium, K+=potassium. BUN= blood urea nitrogen, Cr= creatinine. LDH=lactate dehydrogenase. ALP=alkaline phosphatase, AST=aspartate aminotransferase, ALT=alanine aminotransferase, INR=international normalized ratio, PT=prothrombin time. RBC=red blood cells. WBC= white blood cell count.

Table 2. Results of infectious workup.

-	Result	-	Result
Hepatitis B surface Ag	Negative	Vaginitis PCR*	Negative
Hepatitis B core IgM	Negative	GC/Chlamydia	Negative
Hepatitis C antibody	Negative	Influenza A/B PCR	Negative
Hepatitis A IgM	Negative	QuantiFERON TB	Negative
HIV p24 Ag/IgG Ab	Negative	MonoSpot	Negative
EBV PCR	Negative	RPR	Negative
CMV PCR	Negative	Coccidioides IgG, IgM	Negative
HSV PCR	Negative	Cryptococcal Ag	Negative
CSF culture	Negative	Histoplasma Ag	Negative
Blood cultures	Negative	1,3 Beta-D glucan/galactomannan	Negative

Ag=antigen. Ab=antibody. GC=Neisseria gonorrhea, chlamydia=chlamydia trachomatis. *Vaginitis PCR targets bacterial vaginosis, gardnerella vaginalis, atopobium vaginae, megashpaera-1, candida albicans/glabrata/tropicalis

-	Result (ref range)	-	Result (ref range)
Sedimentation Rate	59 mm/hr (0-29mm/hr)	C-reactive protein	88.9 mg/L (<10mg/L)
ANA	Positive, homogenous 1:40 (< 1:40)	Anti-double stranded DNA	Positive, 118 IU (0-24 IU)
ANCA, PR3/MPO	Negative	Anti-Smith/RNP	Negative
C3	72 mg/dL (90-180 mg/dL)	C4	15 mg/dL (10-40mg/dL)
SSA/SSB	0.5 U/mL (<7.0 U/mL)	DRVVT Ratio	3.44 (<1.12)
Anti-cardiolipin, IgG	< 10 GPL (0-14 GPL)	СРК	25 U/L (0-175 U/L)
Rheumatoid Factor	< 10IU/mL (0-13 IU/mL)	Ferritin	104 ng/mL (13-150ng/mL)

Table 3. Results of pertinent rheumatological workup. ANA= anti-nuclear antibody.

ANCA=anti-neutrophil cytoplasmic antibody. PR3= proteinase 3, MPO=myeloperoxidase, C3= complement C3, C4=complement C4. SSA/SSB= anti-Sjogren's syndrome antibody A/B. RNP=ribonuclear protein. DRVVT= diluted Russell viper venom time. CPK= creatine phosphokinase.

Chest x-ray was notable for new mild bilateral pleural effusions (Fig. 1). Right upper quadrant ultrasound with doppler did not reveal any concerning lesions, and portal vasculature was patent. Subsequent computerized tomography of her abdomen and pelvis without contrast revealed several hepatic lesions concerning micro-abscesses (Fig. 2).

Pertinent results of the infectious workup were: hepatitis A IgM negative, hepatitis B surface antigen and core antibody negative, hepatitis C antibody negative, HIV p24 antigen/IgM/IgG negative, QuantiFERON gold negative, histoplasma antigen negative. The remainder of the infectious

workup is listed in Table **2**, but it was overall unrevealing. Based on the negative infectious workup, the focus was subsequently shifted to a rheumatological workup detailed in Table **3**: estimated sedimentation rate 59 mm/hr, c-reactive protein 88.9, anti-neutrophil antibody 1:40, anti-double stranded DNA 118 IU, anti-nuclear cytoplasm antibody negative, anti-Sjogren's syndrome A/B negative, anti-smith antibody negative, anti-cardiolipin IgG < 10, dilute Russell viper venom time screen ratio (DRVVT) 3.44, C3 72 mg/dL, C4 15 mg/dL, rheumatoid factor < 10, and ferritin 104 ng/mL. Unfortunately, no biopsy was done due to the size and characteristics of the lesions.

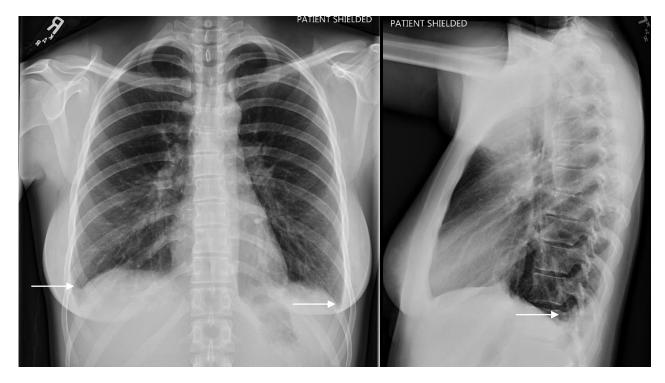

Fig. (1). PA-lateral chest x-ray on admission. Arrows highlight small bilateral pleural effusions.

Multiple Hepatic Micro-Hypodensities

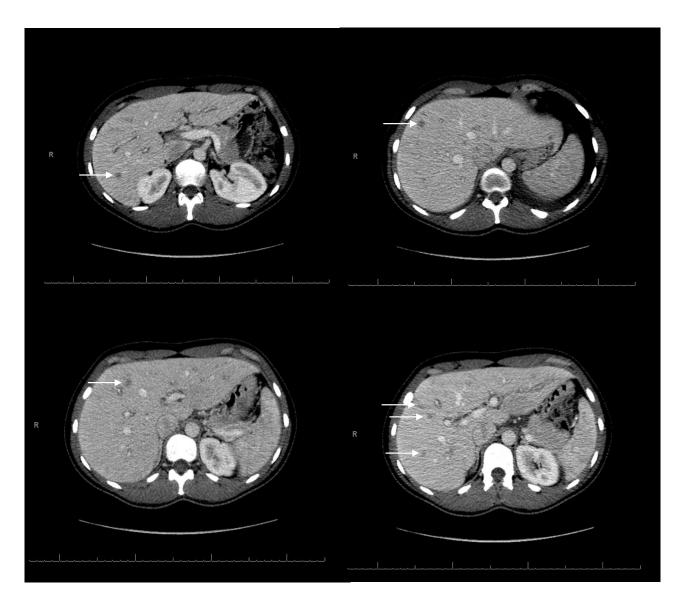

Fig. (2). CT scan without contrast of the abdomen and pelvis. Arrows highlight selected hepatic lesions initially concerning for micro-abscesses.

She was started on broad-spectrum antibiotics with intravenous vancomycin, cefepime, and metronidazole for possible pyogenic vs. amoebic hepatic abscesses. However, she did not improve following three days of IV antibiotics, and her abdominal pain and arthralgia persisted. Based on her strong family history, clinical symptoms, positive anti-dsDNA, positive ANA, low C3, and elevated DRVVT, she was ultimately diagnosed with new-onset SLE. Parenteral corticosteroids were not initially started due to ongoing concern for an underlying infectious process. Her arthralgia, abdominal pain, and fevers started to improve spontaneously with naproxen prior to initiation of parenteral corticosteroids, hence they were not administered, and she was monitored closely. She was discharged on hospital day eight and started on hydroxychloroquine and low-dose prednisone taper as an outpatient with significant clinical improvement.

3. DISCUSSION

Gastrointestinal involvement has been well described and

nearly 40% of all individuals with SLE are reported to have some form of GI involvement in their lifetime [3]. Hepatic involvement is commonly seen as a non-specific transaminitis with either cholestatic or hepatocellular pattern, but clinically significant hepatic dysfunction from SLE is thought to be uncommon [4, 5]. In one review of 40 SLE patients with clinically significant hepatic dysfunction, the underlying etiologies were found to be due to: primary biliary cholangitis (n=3), drug-induced (n=4), viral hepatitis (n=8), NAFLD (n=8), autoimmune hepatitis (n=8) and miscellaneous (n=11)liver involvement from infection [2], cryptogenic cirrhosis [2], lymphoma [1], and indeterminate [6]. Following a median follow-up of 44 months, 5-year serious liver disease-free survival was 93% [5]. Runyon et al. reported that out of 238 SLE patients, 60% of patients were found to have at least one liver function test abnormality, but only 20% showed any existence of a clinical liver disease. The diagnosis of liver disease in that cohort occurred either up to four years before or five years after the diagnosis of SLE [4]. In another retrospective review of 100 SLE patients with transaminitis, only 23% showed an elevation in liver function test thought to be due to SLE hepatic involvement with no other explainable cause for the liver disease [6]. These reports highlight that liver function abnormalities in SLE patients often may have another underlying etiology to explain their abnormality, and true hepatic involvement from SLE is less common. Moreover, frank hepatic lesions in SLE are a rare subset in true hepatic involvement. It is suspected the hepatic lesions in this case were related to a new SLE diagnosis since no other discernable etiology was found. Alanazi et al. reported a similar case in a young woman with SLE who developed right upper quadrant pain, elevated liver function tests, and later was found to have hepatic vasculitis mimicking as liver abscesses. Biopsy of that hepatic lesion showed generalized mild chronic inflammation [7]. Miyake et al. also reported a patient with distinct liver densities and elevated liver function tests that were concerning for lupus-related vasculitis. Biopsy showed inflammatory cell infiltration and subtle necrosis [8]. Both of those cases were treated with high dose corticosteroids with improvement in symptoms and lesions. This case reflected either an underlying vasculitic process or aseptic micro-abscesses directly related to underlying SLE. Unfortunately, no biopsy was done to help aid the diagnostic process. Aseptic liver abscesses have been described in inflammatory bowel disease, particularly Crohn's, but are rare in systemic inflammatory conditions [9]. Maeshima et al. reported a case of aseptic abscesses in a patient with Behcet's disease that improved with corticosteroid therapy [10, 11]. The diagnosis of Behcet's was considered based on her reported painful oral and vaginal lesions but similar lesions in SLE have also been reported [12]. Ultimately, she satisfied the 2019 ACR/EULAR criteria for SLE with positive ANA, arthralgias, mucosal ulcers, pleural effusion, elevated anti-dsDNA, and elevated DRVVT [13, 14]. However, it was noted that her ANA titer is below the recognized titer of 1:80 noted in the most recent ACR/EULAR criteria. Her diagnosis was corroborated by high titers of antidsDNA antibody that has a reported specificity of up to 97.4% and a positive LR > 10 for SLE and her overall clinical picture in this setting was felt to be sufficient to meet the diagnosis of SLE [11].

This case interestingly did not present with a transaminitis. The studies discussed above involved some form of liver function test abnormality consistent with common hepatic findings. This case may have been in its early stages and had not yet reached a point of precipitating a transaminitis, but her serological studies and clinical presentation was consistent with a flare and not a subclinical state suggesting that hepatic involvement may not reflect the underlying stage of SLE.

CONCLUSION

SLE can be difficult to diagnose due to the variability in presentation, organ system involvement, and seropositivity. Symptoms can be non-specific and serological workup can often only be suggestive. Hepatic involvement should be considered if transaminitis is present and not explained by other more common etiologies such as infectious, ischemic, or local inflammatory. Autoimmune hepatitis (AIH) is often a consideration and was on differential. AIH is thought to have distinct pathophysiology from hepatic involvement in SLE but can present similarly with transaminitis, arthralgia, and constitutional symptoms. Apart from ANA, several different auto-antibodies-notably anti-smooth muscle, anti-actin, anti-SLA/LP, and anti-mitochondrial can be involved in AIH and usually does not involve anti-phospholipid antibodies. Moreover, there are no characteristic imaging findings in AIH, unlike with SLE, as seen in this case. Imaging findings are often unremarkable and do not aid in the diagnosis of AIH. AIH histopathological studies often show abundant plasma and lymphocytic infiltration with necrosis compared to SLE involvement, which tends to have milder inflammation with a paucity of lymphocytes. The prognosis without treatment is poor in AIH and can lead to cirrhosis compared to hepatic involvement in SLE, which can be benign [15, 16].

Overall, hepatic involvement varies in degree and character in SLE and should be considered in patients with abdominal symptoms, even in the setting of normal liver function tests. The severity of hepatic involvement can vary and may not reflect the severity of underlying SLE.

ETHICS APPROVAL AND CONSENT TO PARTI-CIPATE

Not applicable.

HUMAN AND ANIMAL RIGHTS

Not applicable.

CONSENT FOR PUBLICATION

Informed consent was taken from all the participants when they were enrolled.

STANDARDS OF REPORTING

CARE guidelines have been followed in this study.

FUNDING

None.

CONFLICT OF INTEREST

The authors have no relevant conflicts of interest or financial supports to disclose. To protect patient privacy, identifying information including names, initials, or hospital rooms are not described in manuscript and figures.

ACKNOWLEDGEMENTS

Declared none.

REFERENCES

- Fava A, Petri M. Systemic lupus erythematosus: Diagnosis and clinical management. J Autoimmun 2019; 96: 1-13.
- [http://dx.doi.org/10.1016/j.jaut.2018.11.001] [PMID: 30448290]
- Brewer BN, Kamen DL. Gastrointestinal and hepatic disease in systemic lupus erythematosus. Rheum Dis Clin North Am 2018; 44(1): 165-75.
 [http://dx.doi.org/10.1016/j.rdc.2017.09.011] [PMID: 29149925]
- [3] Hoffman BI, Katz WA. The gastrointestinal manifestations of systemic lupus erythematosus: A review of the literature. Semin Arthritis Rheum 1980; 9(4): 237-47.
 [http://dx.doi.org/10.1016/0049-0172(80)90016-5] [PMID: 6996096]

- [4] Runyon BA, LaBrecque DR, Anuras S. The spectrum of liver disease in systemic lupus erythematosus. Report of 33 histologically-proved cases and review of the literature. Am J Med 1980; 69(2): 187-94. [http://dx.doi.org/10.1016/0002-9343(80)90378-2] [PMID: 7405944]
- [5] Chowdhary VR, Crowson CS, Poterucha JJ, Moder KG. Liver involvement in systemic lupus erythematosus: Case review of 40 patients. J Rheumatol 2008; 35(11): 2159-64. [http://dx.doi.org/10.3899/jrheum.080336] [PMID: 18793002]
- [6] Miller MH, Urowitz MB, Gladman DD, Blendis LM. The liver in systemic lupus erythematosus. Q J Med 1984; 53(211): 401-9. [PMID: 6484120]
- [7] Alanazi T, Alqahtani M, Al Duraihim H, et al. Hepatic vasculitis mimicking liver abscesses in a patient with systemic lupus erythematosus. Ann Saudi Med 2009; 29(6): 474-7. [http://dx.doi.org/10.4103/0256-4947.57172] [PMID: 19847087]
- [8] Miyake Y, Tada S, Nakamura Y, Kojima K, Takeda N, Jitsunari F. [A young male of systemic lupus erythematosus with hepatic lesions showing multiple low density spots in CT of liver]. Nihon Rinsho Meneki Gakkai Kaishi 1999; 22(1): 23-9. [Article in Japanese]. [http://dx.doi.org/10.2177/jsci.22.23] [PMID: 11185688]
- Zakout R, Fonseca M, Santos JM, et al. Multiple aseptic liver abscesses as the initial manifestation of Crohn's disease: Report of a case. Dis Colon Rectum 2009; 52(2): 343-5.
 [http://dx.doi.org/10.1007/DCR.0b013e318199db60] [PMID: 19279433]
- [10] Maeshima K, Ishii K, Inoue M, Himeno K, Seike M. Behçet's disease

complicated by multiple aseptic abscesses of the liver and spleen. World J Gastroenterol 2013; 19(20): 3165-8.

- [http://dx.doi.org/10.3748/wjg.v19.i20.3165] [PMID: 23717000]
- [11] Kavanaugh AF, Solomon DH. Guidelines for immunologic laboratory testing in the rheumatic diseases: Anti-DNA antibody tests. Arthritis Rheum 2002; 47(5): 546-55.
- [http://dx.doi.org/10.1002/art.10558] [PMID: 12382306] [12] Uva L, Miguel D, Pinheiro C, Freitas JP, Marques Gomes M, Filipe P.
- Cutaneous manifestations of systemic lupus erythematosus. Autoimmune Dis 2012; 2012834291 [http://dx.doi.org/10.1155/2012/834291] [PMID: 22888407]
- [13] Aringer M, Costenbader K, Daikh D, et al. 2019 European league against rheumatism/american college of rheumatology classification criteria for systemic lupus erythematosus. Arthritis Rheumatol 2019; 71(9): 1400-12.
 - [http://dx.doi.org/10.1002/art.40930] [PMID: 31385462]
- [14] Gibson T, Myers AR. Subclinical liver disease in systemic lupus erythematosus. J Rheumatol 1981; 8(5): 752-9. IDMID: 72107751
- [PMID: 7310775]
 [15] Heneghan MA, Yeoman AD, Verma S, Smith AD, Longhi MS. Autoimmune hepatitis. Lancet 2013; 382(9902): 1433-44.
 [http://dx.doi.org/10.1016/S0140-6736(12)62163-1] [PMID: 23768844]
- [16] Hofer H, Oesterreicher C, Wrba F, Ferenci P, Penner E. Centrilobular necrosis in autoimmune hepatitis: A histological feature associated with acute clinical presentation. J Clin Pathol 2006; 59(3): 246-9. [http://dx.doi.org/10.1136/jcp.2005.029348] [PMID: 16505273]

© 2020 Mathapathi and Preziosi.

This is an open access article distributed under the terms of the Creative Commons Attribution 4.0 International Public License (CC-BY 4.0), a copy of which is available at: (https://creativecommons.org/licenses/by/4.0/legalcode). This license permits unrestricted use, distribution, and reproduction in any medium, provided the original author and source are credited.